Case Report

Deep Brain Stimulation of Anterior Thalamic Nuclei for Intractable Epilepsy in Thailand: Case Report

Atthaporn Boongird MD*, Apisit Boongird MD**, Chaiyos Khongkhatithum MD***, Lunliya Thampratankul MD***, Anannit Visudtibhan MD***

* Division of Neurosurgery, Department of Surgery, Faculty of Medicine Ramathibodi Hospital, Mahidol University, Bangkok, Thailand

** Division of Neurosurgery, Department of medicine, Faculty of Medicine Ramathibodi Hospital, Mahidol University, Bangkok, Thailand

*** Division of Neurosurgery, Department of pediatrics, Faculty of Medicine Ramathibodi Hospital, Mahidol University, Bangkok, Thailand

Neurostimulation can be an alternative treatment for medically intractable epilepsy, especially when the resective surgery could not be performed. The author reported a case of 19-year-old, right-handed male patient who had a history of intractable epilepsy for 11 years after post viral encephalitis associated with status epilepticus. Following the failure of antiepileptic medications and then resective surgery, anterior thalamic deep brain stimulation (DBS) was performed. Indirect targeting of anterior thalamic nuclei could not be used because of asymmetric brain shift from prior multilobar resections. Direct targeting of anterior thalamic nuclei from MRI T1 sequence, Short Tau Inversion Recovery (STIR) sequence combined neurophysiological mapping by microelectrode recording were used as a technique for implantation of DBS electrodes. The stimulation was turned on with 145 Hz, pulse width 90 microseconds, 5 volts with cycling mode 1 minute "on" and 5 minutes "Off". The antiepileptic medications continued the same as pre-operative state. Sixty percent seizure reduction was achieved in 24 months after surgery. There were no side effects of DBS during the follow-up period.

Anterior thalamic DBS can be performed safely with satisfactory seizure outcomes. Direct targeting of anterior thalamic nuclei combination with microelectrode recording can be very helpful, especially when asymmetric basal ganglion structures were detected.

Keywords: Anterior thalamic DBS, Medically intractable epilepsy, Neurostimulation

J Med Assoc Thai 2016; 99 (Suppl. 3): S126-S129 Full text. e-Journal: http://www.jmatonline.com

The surgical treatments of medically intractable epilepsy included surgical resection of epileptogenic zone, resection of epileptogenic lesion aiming for curative treatment and other disconnection procedures aiming for curative and palliative treatment. The epileptogenic zone can be located on eloquent cortex and sometimes difficult to localize especially in diffuse pathology or multiple foci in origin(s). Aggressive resection in these locations carried major risks of permanent neurological deficits. Alternatively, neuromodulation for epilepsy network may be another surgical option to complete the comprehensive care of epilepsy surgeries. The effectiveness of anterior thalamic stimulation for epilepsy control was reported in a randomized controlled trial (SANTE) in 2010⁽¹⁾, later for the long-term outcome in 2015⁽²⁾ and other medical centers around the world^(3,4). The present study reports the first bilateral anterior thalamic nucleus deep brain stimulation for intractable epilepsy in Thailand.

Case Report

A 19-year-old, right-handed male patient who had a history of chronic intractable epilepsy for 11 years after post viral encephalitis associated with status epilepticus. He underwent a resection of a small arteriovenous malformation at the left temporal pole 2 years earlier, which did not relieve his habitual seizures. Because of his disabling seizures, he had undergone subdural electrodes evaluation, followed by left mesial frontal resection and standard left temporal lobectomy. The pathology revealed encephalomalacic changes of left amygdala and gliosis

Correspondence to:

Boongird A, Neurosurgical Unit, Department of Surgery, Faculty of Medicine Ramathibodi Hospital, Mahidol University, Bangkok 10400, Thailand. Phone: +66-2-2011315, Fax: +66-2-2011316 E-mail: atthaporn_bg@yahoo.com

of hippocampus and mesial frontal tissue. Unfortunately, the recurrent seizures occurred after 6 months of surgery. His seizures occurred in clusters, averaging about 8 seizures per month with complex motor seizures and secondary generalized tonic clonic seizures. The persistent interictal spikes were recorded over left posterior temporo-parietal region. The further resection on left dominant hemisphere was not recommended because the higher risks of postoperative neurological deficits, especially language function and the higher recurrent seizures rate from the history of post viral encephalitis with status epilepticus. His antiepileptic medications included gabapentin 1,800 mg per day, levetiracetam 3,000 mg per day and lamotrigine 400 mg per day. The neuromodulation techniques, including vagal nerve stimulation and deep brain stimulation, can be the alternative surgical options to improve the seizure control and quality of life. Informed consent for surgery was obtained after all risks and benefits of deep brain stimulation for epilepsy control were explained.

Pre-operative evaluations included scalp EEG, volumetric 3T-MRI (Phillips) (T1 with gadolinium and STIR sequence) and neuropsychological tests. The targeting anterior nucleus of thalamic (ANT) was performed by stealth station (S7, Medtronic) few days prior surgical date. The combination of direct targeting and indirect targeting of ANT were applied. The transventricular trajectory was planned with respect to important vascular structures such as choroid plexus, thalamostriate veins. The patient underwent Cosman-Roberts-Wells (CRW) stereotactic frame placement under local anesthesia in the morning of the operative date. Volumetric axial CT brain with contrast was done and fused with pre-operative MRI data. Then, the patient was intubated and microelectrode records were performed under general anesthesia. The surgery began on the left side, in which the ventricle is normally larger and ANT is smaller than the right side. The top of ANT was defined by the pattern changes from silent ventricular area into thalamic neuronal activities. The depth of electrodes was targeted about 7 mm from the top of thalamus and confirmed by lateral fluoroscopy. The procedures were the same on the right side, although the activities of neuron seem to be more robust than the left side (Fig. 1). The neurostimulator (Medtronic, kinetra) was connected to the DBS leads (Medtronic, 3389) after removal of the frame. The patient was doing well after surgery and discharged on the third-day post-operative. The post-operative CT brain (on the second day) revealed minimal pneumocephalus

without postoperative bleeding. The postoperative MRI brain T1 revealed good electrodes' positions in the bilateral ANT (Fig. 2). The patient initially was followed-up every 2 weeks during stimulation adjustment starting from 3 volts, frequency at 145 Hz, pulse width 90 microseconds with cycling mode 1 minute "on" and 5 minutes "off" and gradually increased to 5 volts. His seizure was improved overall with 60 percent reduction in frequency and duration during a two-year follow-up period. Only few secondary generalized tonic-clonic seizures were reported, when battery accidentally shut off itself. No other side effects were reported.

Discussion

Data from animal epilepsy models of anterior nucleus of thalamus stimulation in seizure control were reviewed and demonstrated the effectiveness to control epilepsy⁽⁵⁻⁷⁾. The SANTE trial outcomes and other retrospective data reassured the effectiveness of ANT stimulation as an option for improving seizure control and quality of life of these medically intractable epilepsy patients⁽²⁾. Indications of surgery for these patients are: firstly, the refractory epileptic patient with disabling seizures, which affect quality of life; secondly, the epileptogenic zone cannot be safely treated by resective procedures; and lastly, the patient passes the neuropsychological evaluation.

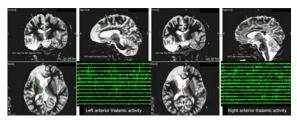

Fig. 1 The direct targeting of bilateral anterior nucleus of thalamus in asymmetric brain with microelectrode recording signals.

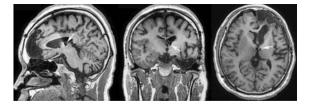

Fig. 2 Post-operative MRI electrode positions of bilateral anterior thalamic deep brain stimulation (white arrows).

The anterior nucleus of thalamus (ANT) is part of the circuit of Papez. This nucleus locates at the most rostral part of thalamus which is also called anterior tubercle. Its complex anatomy of this nucleus is divided into 3 parts known as anteroventral (AV, large principle nucleus), anteromedial (AM) and anterodorsal (AD)⁽⁸⁾. The large principle nucleus is about 4x5x10 mm³ in dimension. The input of ANT mainly arises from hippocampus, fornix and mammillothalamic tract, respectively. The output of ANT goes to cingulate gyrus and paralimblic structures to complete the circuit of Papez. The boundary of ANT is also important for direct targeting this small nucleus. The ventricular system serves as the border anteriorly and superiorly. The mammillothalamic tract connects into this nucleus inferiorly in coronal and sagittal plane. The lateral boundary separates from other thalamic nucleus by internal laminae.

Imaging sequence of ANT complex can be visualized from both MRI T1 and STIR. The STIR seems to increase the contrast between grey and white matter better than T2 sequence. The most important anatomical landmark for defining ANT is the identification of mammillothalamic tract, which can be followed as a dark signal from mammillary body to ANT. The mammillothalamic tract can be easily seen in coronal and sagittal view during the planning⁽⁹⁾.

Targeting the ANT can be done indirectly from brain atlas by locating the midcommissural point (MCP) (Antero-posterior 0-2mm anterior to MCP, Lateral 5-6 mm from MCP and Vertical 12 mm superior to MCP). However, our case is a good example of brain asymmetry from previous surgery. The smaller left anterior thalamic nuclei can be observed on volumetric MRI, which most likely caused by wallerian degeneration from previous surgery. The indirect stereotactic coordinates put the target in the ventricular system at 12 mm above MCP. The final target of the left side is 8 mm above MCP, which is better visualized by direct targeting of ANT. The transventricular trajectory can cause some brain shift after CSF leakage, despite prevention with fibrin glue during assembling of the targeting device. This is the reason why the left side is being targeted first, except for the smaller nucleus as compared to the right side. Additional findings included the more robust neuronal activities on microelectrode recording in the right side, which corresponded to preoperative MRI anatomical data. Even though, the neuronal signal of ANT may not be different from other thalamic nuclei, unlike subthalamic nucleus targeting. The neurophysiological target with microelectrode helps defining the top of ANT and possible the 4 mm thickness of this nucleus. The benefit of microelectrode recording is controversial in various centers⁽⁹⁾. The disadvantages of microelectrode recording included the risks of vascular injury with the sharp tip of electrodes, which can be avoided by pre-operative trajectory planning. Furthermore, the outcome correlation of electrode position was recently reported for good responder targets. Direct targeting of ANT is essential for the precision and effectiveness of the epilepsy outcomes⁽¹⁰⁾.

In conclusion, the anterior thalamic DBS can be offered as a treatment option for intractable epilepsy. The safety and effectiveness were well reported in the literatures⁽¹¹⁻¹³⁾. The present study reported the first anterior thalamic DBS for intractable epilepsy in Thailand. Direct targeting of anterior thalamic nuclei combination with microelectrode recording can be very helpful, especially when asymmetric basal ganglion structures were detected.

What is already known on this topic?

The anterior thalamic DBS is a new technique for controlling loop of epileptic network. The treatment is emerging after clinical trial and will be an option for specific group of intractable epilepsy.

What this study adds?

The first case experienced in Thailand with the method of targeting small nuclei, especially when asymmetrical basal ganglion was detected.

Potential conflicts of interest

None.

References

- 1. Fisher R, Salanova V, Witt T, Worth R, Henry T, Gross R, et al. Electrical stimulation of the anterior nucleus of thalamus for treatment of refractory epilepsy. Epilepsia 2010; 51: 899-908.
- 2. Salanova V, Witt T, Worth R, Henry TR, Gross RE, Nazzaro JM, et al. Long-term efficacy and safety of thalamic stimulation for drug-resistant partial epilepsy. Neurology 2015; 84: 1017-25.
- Kerrigan JF, Litt B, Fisher RS, Cranstoun S, French JA, Blum DE, et al. Electrical stimulation of the anterior nucleus of the thalamus for the treatment of intractable epilepsy. Epilepsia 2004; 45: 346-54.
- 4. Lim SN, Lee ST, Tsai YT, Chen IA, Tu PH, Chen JL, et al. Electrical stimulation of the anterior nucleus of the thalamus for intractable epilepsy: a long-

term follow-up study. Epilepsia 2007; 48: 342-7.

- Zhong XL, Yu JT, Zhang Q, Wang ND, Tan L. Deep brain stimulation for epilepsy in clinical practice and in animal models. Brain Res Bull 2011; 85: 81-8.
- Graber KD, Fisher RS. Deep brain stimulation for epilepsy: animal models. In: Noebels JL, Avoli M, Rogawski MA, Olsen RW, Delgado-Escueta AV, editors. Jasper's basic mechanisms of the epilepsies. 4th ed. Bethesda, MD: National Center for Biotechnology Information (US); 2012: 1025-40.
- 7. Jou SB, Kao IF, Yi PL, Chang FC. Electrical stimulation of left anterior thalamic nucleus with high-frequency and low-intensity currents reduces the rate of pilocarpine-induced epilepsy in rats. Seizure 2013; 22: 221-9.
- Malcolm B. Carpenter JS. Human neuroanatomy. 8th ed. Baltimore: Williams&Wilkins; 1983.
- 9. Mottonen T, Katisko J, Haapasalo J, Tahtinen T, Kiekara T, Kahara V, et al. Defining the anterior

nucleus of the thalamus (ANT) as a deep brain stimulation target in refractory epilepsy: Delineation using 3 T MRI and intraoperative microelectrode recording. Neuroimage Clin 2015; 7:823-9.

- Lehtimaki K, Mottonen T, Jarventausta K, Katisko J, Tahtinen T, Haapasalo J, et al. Outcome based definition of the anterior thalamic deep brain stimulation target in refractory epilepsy. Brain Stimul 2016; 9: 268-75.
- Chambers A, Bowen JM. Electrical stimulation for drug-resistant epilepsy: an evidence-based analysis. Ont Health Technol Assess Ser 2013; 13: 1-37.
- 12. Fisher RS, Velasco AL. Electrical brain stimulation for epilepsy. Nat Rev Neurol 2014; 10: 261-70.
- 13. Pereira EA, Green AL, Stacey RJ, Aziz TZ. Refractory epilepsy and deep brain stimulation. J Clin Neurosci 2012; 19: 27-33.

รายงานการผ่าตัดรักษาอาการโรคลมชักที่ดื้อต่อยาโดยวิธีการกระตุ้นไฟฟ้าสมองส่วนหน้าของธาลามัสในประเทศไทย

อัตถพร บุญเกิด, อภิสิทธิ์ บุญเกิด, ชัยยศ คงคติธรรม, ลัลลิยา ธรรมประทานกุล, อนันต[์]นิตย ์วิสุทธิพันธ*์*

การกระตุ้นไฟฟ้าในระบบประสาทส่วนหน้าของธาลามัสทั้งสองข้าง สามารถข่ายบรรเทาอาการของโรคลมซักที่ดื้อค่อการรักษาค้วยยากันซัก และการผ่าตัดเอาจุดกำเนิดโรคลมซักออกไม่สามารถทำได้ปลอดภัยจากภาวะแทรกซ้อนทางระบบประสาท ผู้นิพนธ์รายงานตัวอย่างผู้ป่วยหนึ่งรายที่เป็น โรคลมซักตามหลังไข้สมองอักเสบและได้รับการผ่าตัดสมองสามครั้งแต่ยังมีอาการซักที่ยากต่อการควบคุมรักษาตลอดเวลา 11 ปี การ ผ่าตัดฝังอิเล็กโทรดและเครื่องกระตุ้นไฟฟ้าสมองส่วนลึกส่วนหน้าของธาลามัส ไม่สามารถทำได้ด้วยการคำนวนจากพิกัดมาตรฐาน เนื่องจากตำแหน่งของธาลามัสสองข้างไม่สมมาตรจากการเคลื่อนที่ของสมอง ตามหลังการผ่าตัดสมองบางส่วนออกไปการกำหนดพิกัดโดยตรงจากภาพถ่าย คลื่นสะท้อนแม่เหล็ก (T1, STIR) ร่วมกับการตรวจสัญญาณเซลล์สมอง สามารถทำให้การฝังอิเล็กโทรดสามารถทำได้แม่นยำยิ่งขึ้น ในระหว่าง การกระตุ้นไฟฟ้าสมองผู้ป่วยได้รับยากันซักเหมือนก่อนผ่าตัดในระยะเวลาติดตามการรักษา 24 เดือน สามารถช่ายควบคุมซักและลดความรุนแรง ของอาการ ได้ดีขึ้นร้อยละ 60 โดยไม่พบผลข้างเคียงของผ่าตัดฝังเครื่องกระตุ้นหรือการกระตุ้นไฟฟ้าสมองส่วนหน้าของธาลามัส สามารถทำได้ปลอดภัย และสามารถควบคุมอาการลมซักไต่ดีขึ้นการกำหนดจุดฝังอิเล็กโทรดสามารถทำได้แม่นยำ โดยการใชวธิถารเลือกตำแหน่งส่วนหน้าของธาลามัสโดยตรง จากภาพแสดงคลื่นสะท้อนแม่เหล็กของสมอง และตรวจสัญญาณประสาทในห้องผ่าทั่ดคร่ามการให้วิธีกรรณีที่สมองไม่สมมาตรกัน