Case Report

Benign Lymphoepithelial Cyst of Parotid Glands in HIV-Positive Patient

Natthaporn Piyasatukit MD*, Surajit Awsakulsutthi MD*, Jutatip Kintarak MD**

* Department of Surgery, Faculty of Medicine, Thammasat University, Pathumthani, Thailand

Parotid enlargement mostly results from benign lymphoepithelial cysts (BLCs) in HIV-positive patients, as this can often be the first indication of human immunodeficiency virus infection. BLCs develop secondary to a benign lymphoproliferative disease that is not a tumor but HIV-related reaction, yet pathophysiology was still unclear. FNA cytology is considered the basic and minimal invasive diagnostic tool. BLCs can expand and distort the patient's facial appearance. This is a cosmetically deforming disease entity as well as the many treatments that accompany it. Choices of treatment are anti-retroviral therapy, repeated fine-needle aspiration and drainage, radiotherapy, sclerotherapy and surgery. The patient presented in this paper is a surgical case control for our findings upon review of the literature. Based on this case control and our review of the literature, it is concluded that surgical intervention offers the best complete response to the disease and cosmetic result for these patients.

Keywords: Benign lymphoepithelial cyst, Parotid mass, HIV

J Med Assoc Thai 2015; 98 (Suppl. 3): S141-S145 Full text. e-Journal: http://www.jmatonline.com

Parotid mass is common in head and neck tumors. Most parotid masses are benign tumor (60-70%)⁽¹⁾. In an increasing number of incidence of HIV infection, many HIV-infected patients will present with a neck mass during their illness. The differential diagnosis includes neoplasm, infection, HIV lymphadenopathy and parotid disease. Parotid enlargement mostly results from benign lymphoepithelial cysts (BLCs) that develop secondary to a benign lymphoproliferative disease that pathophysiologically is not a tumor, but an HIV-related reaction known as "Benign lymphoepithelial cyst".

Case Report

A 45-year-old Thai man, presented with a mass at the left cheek, and was referred by a provincial hospital to the plastic outpatient department of Thammasat University Hospital, Thailand. His preoperative laboratory screening anti-HIV was positive. His present illness was a slowly growing mass at the left cheek with no history of pain or discharge (Fig. 1).

Correspondence to:

Piyasatukit N, Deparment of Surgery, Faculty of Medicine, Thammasat University (Rangsit Campus), 95 Paholyotin Road, Klongluang, Pathumthani 12120, Thailand.

Phone: +66-2-9269523, Fax: +66-2-9269530

E-mail: nplinn@hotmail.com

For this reason, he was referred.

On physical examination, an enlarged, well-circumscribed, movable left parotid mass measuring 5 centimeters was identified over the mandible angle. There was no facial palsy. On intraoral examination, the mucosa was moist and normal in appearance. No evidence of oral manifestation of HIV was presented. Milking of the left parotid gland produced minimal clear salivary flow through Stensen's orifice. We noted

His concerns were cosmetic in nature and

malignant awareness. At the hospital, he had undergone

two times of FNA for cytology. The patient had been

told that the result was negative for malignancy. Laboratory screening anti-HIV was done and revealed

positive. The mass had been smaller after the

aspirations performed. It had slowly grown up again.

A computerized tomography was obtained a well-defined border mixed enhancing solid and cystic mass 2.3x2.8 centimeters at inferior aspect of superficial lobe of parotid gland (Fig. 2).

neither abnormalities of the right parotid salivary gland

nor cervical lymphadenopathy.

Repeated FNA was performed then mild turbid serosanguinous fluid 3 milliliters was sent for official histopathological report and acid-fast bacterial (AFB) stain. Cytological diagnosis was lymphoepithelial lesion and AFB was not found.

^{**} Department of Pathology, Faculty of Medicine, Thammasat University, Pathumthani, Thailand

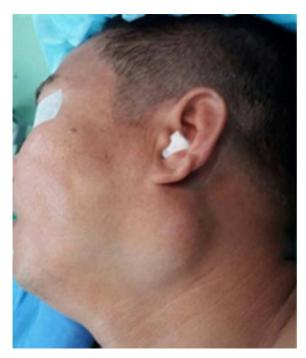

Fig. 1 An enlarged, well-circumscribed, movable left parotid mass measuring 5 centimeters was identified over the mandible angle.

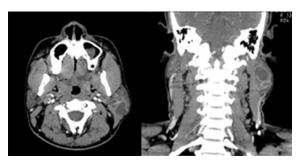

Fig. 2 A computerized tomographic was obtained a well-defined border mixed enhancing solid and cystic mass 2.3x2.8 centimeters at inferior aspect of superficial lobe of parotid gland.

He had no underlying disease or other illness, but anti-HIV was positive from the pre-operative laboratory screening. Standard of care for HIV infection was done. Blood studies revealed CD4 count 264 cell/mm³ (11.67%). VDRL, HBsAg and Anti-HCV were negative.

Left parotidectomy was performed. Intraoperative finding was the compound cystic mass involved superficial and deep lobe of the left parotid gland attached to sternocleidomastoid and posterior belle of the digastric muscle, but invaded neither nerves

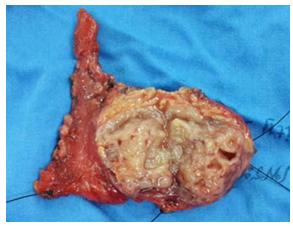

Fig. 3 Gloss pathology showed compound cystic mass.

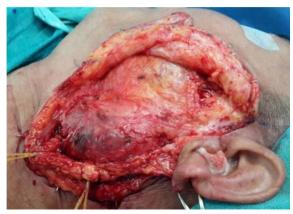

Fig. 4 Intraoperative finding was left parotid mass involved superficial and deep lobe attached to sternocleidomastoid muscle. No lymph node enlargement.

nor adjacent organs. Lymph nodes were not found (Fig. 3,4). The final operation was total parotidectomy.

A post-operative Jackson-Pratt drain was placed for prophylaxis fluids draining. The length of stay was 5 days. At the first follow-up at seventh post-operative day, the drain was removed. A post-operative complication was the neurapraxia of the marginal mandibular branch and frontal branch of the facial nerve that fully recovered in 2 weeks. The 1-month follow-up on this patient represents with no postoperative morbidity, normal facial nerve function, and a well healed scar. The medical treatments of HIV infection in the perioperative period and in the long term were performed.

Histological findings reveal a cystic space lined by multilayered squamous epithelium with subepithelial florid lymphoid hyperplasia (Fig. 5).

Discussion and literature review

Lymphoepithelial cysts are known to arise in the lateral cervical areas, which are referred to as branchial cleft cysts or in the oral mucosa. In addition to these 2 major sites, the parotid gland has been recognize as parotid gland enlargement is reported to occur in approximately 1-10% of HIV-infected patients⁽²⁾. Benign lymphoepithelial cysts (BLCs) that develop secondary to a benign lymphoproliferative disease. It is common in adult and children not on ART. This can

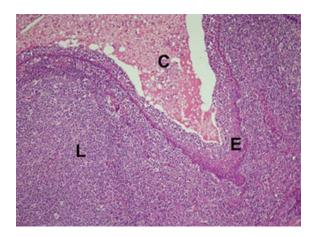

Fig. 5 Histologic section reveals a cystic space (C) lined by multilayered squamous epithelium (E) with subepithelial florid lymphoid hyperplasia (L). Proprietary by Kintarak J.

often be the first indication of human immunodeficiency virus infection.

Numerous terms and wide spectrum of disease have been used to describe lymphatic parotid enlargement including; Benign lymphoepithelial lesions (BLEL), Benign lymphoepithelial cysts (BLEC), Cystic BLEL, AIDS-related lymphadenopathy, Diffuse infiltrative lymphocytosis syndrome (DILS), Cystic lymphoid hyperplasia, HIV-associated salivary gland disease⁽²⁾, and Lymphoepithelial sialadenitis (LESA) of Sjogren syndrome. Therefore, lymphatic parotid enlargement can be both HIV-related and unrelated reaction.

BLEC has two hypothesized etiologic mechanisms. The first pathogenesis is "sialadenitisbased theory" that starts from the dilatation of ducts due to duct epithelial hyperplasia, which might be stimulated by lymphocytic infiltration in focal sialadenitis and consequent cystic enlargement of dilated ductal lumina then the lesion is demarcated from the parotid tissue because of granulation tissue reaction, which may be completed in fibrous capsules^(2,3). The second hypothesized "obstructive theory" is that HIV-related reactive lymphoproliferation and of the intraparotid lymph nodes with interstitial lymphoid infiltrate, causing entrapped lymphoepithelial lesions of striated ducts with basal cell hyperplasia. The frequent progression to a multifocal cystic lymphoepithelial lesion⁽⁴⁻⁷⁾.

Table 1. Advantages and disadvantages of treatment for benign lymphoepithelial cysts of the parotid gland

	Advantage	Disadvantages
HAART therapy	Noninvasive Standard of care for HIV	Incomplete response
	Not need hospital stay	
FNA drainage	Minimally invasive	Temporaty improvement, high recurrence rate
	Avoids radiation	Multiple treatments
	Not need hospital stay	•
Radiation therapy	Noninvasive	Therapeutic doses of radiation (24 Gray)
	Avoids needle stick	Side effects include xerostomia, skin necrosis, mucositis
	Not need hospital stay	Incomplete response
Sclerotherapy	Minimally invasive	Multiple treatments
	Avoids radiation	Varying degrees of drug toxicities ranging from rash to pulmonary fibrosis
	Not need hospital stay	Incomplete response
		Fibrosis makes future surgery more difficult
Surgery	Complete response	General anesthesia
	Avoids radiation	In hospital stay
		2-6-hour invasive procedure
		Surgical scar
		Surgical complications; hematoma (7%), facial nerve injury (2.3-6%),
		Frey's syndrome (5%), recurrence (2%) in the remaning parotid tissue

Clinical features are slow growing, soft, cyst-like, painless masses involving the superficial lobe, commonly bilateral and multiple, cervical lymphadenopathy, rarely with facial nerve involvement and can cause gross facial deformities (5,6,8-10). There are 3% dysplastic changes in a study (3). In addition, there have been no definite cases of LE carcinomas arising from LE cysts reported in the literature.

Fine needle aspiration (FNA) cytology is considered the basic and minimal invasive diagnostic and therapeutic tool. Characteristic triad of squamous cells, lymphocytes and foamy macrophages⁽⁸⁻¹⁰⁾.

Imaging modalities (e.g. ultrasonography, computed tomography (CT) and magnetic resonance imaging (MRI) are generally not required^(8,10).

The differential diagnosis of parotid cysts includes: Branchial cysts, Salivary duct cysts, Traumatic sialocoeles, Sjogren's syndrome, Lymphangiomas, Cryptococcus, polycystic parotid disease, Cystic tumors such as Warthin's, Mucoepidermoid carcinoma and Cystadenocarcinoma, Cystic metastases from cutaneous squamous cellcarcinoma and Melanoma, Hydatid cysts, Tuberculous abscesses, and even possible confusion with a Lipoma⁽¹¹⁾.

A unilateral, solid mass with involve of the skin, cranial nerve 7, fixed nature should lead to an imaging and FNA to exclude an infection or malignant processTreatment for benign lymphoepithelial cyst is sought mainly for cosmetic reasons⁽⁸⁾. This clinical commentary analyzes the cosmetically deforming disease entity, and the many treatments that accompany it, and includes conservative treat with institution of highly active antiretroviral therapy (HAART), repeated fine-needle aspiration and drainage, radiotherapy, sclerotherapy and surgery^(5,8,10,11).

A literature review of the aforementioned treatments for BLEC summarizes the advantages and disadvantages, duration of procedures and the cost of treatment for BLEC⁽¹¹⁾.

HAART therapy is theorized to correct the root cause of BLEC. This has not been shown to be quantitatively effective in decreasing the size of the lesions.

Repeated fine-needle aspiration and drainage is a popular treatment, which rules out the possibility of another pathologic condition. Cysts can be drained up to twice per month, but there is a 100% recurrence. For radiation therapy, in 1995 and 1999 studies showed not only fewer responses and no long-term local control, but also many side effects of radiation.

Sclerotherapy injections includes multiple sclerotic agents, e.g. sodium morrhuate, doxycycline, ethanol, bleomycin, and OK-432 (picibanil), that easily be done as an outpatient. Need Multiple treatments and there are varying degrees of drug toxicities *e.g.* local edema/erythema, rash, low-grade fever, and Lifethreatening irreversible pulmonary fibrosis. Sclerosing agents produce inflammation and fibrosis makes future surgery more difficult.

The role of surgery is now limited to the few cases of diagnostic uncertainty or patients with deforming lesion.

Reservations regarding parotidectomy in HIV-infected patients include the following: immunocompromised patients have a higher rate of postoperative infections, there is an unnecessary risk of HIV transmission imposed on the surgeon and the surgical team, and there could be facial nerve injury.

The medical treatment of HIVpatients in the perioperative period has been developed, and with the advent of viral load measurement, the risks of HIV transmission during surgery have been dramatically reduced. Recent studies show that the postoperative rate of infection in HIV-infected patients is similar to that in the normal population. In the hands of an experienced surgeon, parotid gland surgery for benign disease has been shown to have a permanent paresis rate of 2.3% (one or more branches of the facial nerve), while partial superficial parotidectomy has a permanent paresis rate of 0%⁽¹¹⁾.

Conclusion

Human immunodeficiency virus testing is recommended for patients with benign lymphoepithelial cysts, as this can often be the first indication of HIV infection.

Fine needle aspiration (FNA), a relatively non-traumatic procedure, could represent both a diagnostic and a therapeutic tool in parotid BLECs. There are many choices of treatment; anti-retroviral therapy, repeated fine-needle aspiration and drainage, radiotherapy, sclerotherapy and surgery. Surgery is the gold standard treatment for BLEC, as evidenced by this literature review and case example.

Potential conflicts of interest

None.

References

1. Rodriguez ED, Losee JE, Neligan PC. Plastic surgery: Volume 3: craniofacial, head and neck

- surgery and pediatric plastic surgery (Expert Consult-Online). London: Elsevier Health Sciences; 2012.
- Shanti RM, Aziz SR. HIV-associated salivary gland disease. Oral Maxillofac Surg Clin North Am 2009; 21:339-43.
- 3. Wu L, Cheng J, Maruyama S, Yamazaki M, Tsuneki M, Lu Y, et al. Lymphoepithelial cyst of the parotid gland: its possible histopathogenesis based on clinicopathologic analysis of 64 cases. Hum Pathol 2009; 40: 683-92.
- Ihrler S, Zietz C, Riederer A, Diebold J, Lohrs U. HIV-related parotid lymphoepithelial cysts. Immunohistochemistry and 3-D reconstruction of surgical and autopsy material with special reference to formal pathogenesis. Virchows Arch 1996; 429: 139-47.
- 5. Mandel L, Hong J. HIV-associated parotid lymphoepithelial cysts. J Am Dent Assoc 1999; 130: 528-32.
- 6. Mandel L, Tomkoria A. Differentiating HIV-1

- parotid cysts from papillary cystadenoma lymphomatosum. J Am Dent Assoc 2000; 131: 772-6.
- Maiorano E, Favia G, Viale G Lymphoepithelial cysts of salivary glands: an immunohistochemical study of HIV-related and HIV-unrelated lesions. Hum Pathol 1998; 29: 260-5.
- 8. Sujatha D, Babitha K, Prasad RS, Pai A. Parotid lymphoepithelial cysts in human immunodeficiency virus: a review. J Laryngol Otol 2013; 127: 1046-9.
- Favia G, Capodiferro S, Scivetti M, Lacaita MG, Filosa A, Lo ML. Multiple parotid lymphoepithelial cysts in patients with HIV-infection: report of two cases. Oral Dis 2004; 10: 151-4.
- Meyer E, Lubbe DE, Fagan JJ. Alcohol sclerotherapy of human immunodeficiency virus related parotid lymphoepithelial cysts. J Laryngol Otol 2009; 123: 422-5.
- 11. Steehler MK, Steehler MW, Davison SP. Benign lymphoepithelial cysts of the parotid: long-term surgical results. HIV AIDS (Auckl) 2012; 4: 81-6.

Lymphoepithelial ของต่อมพาโรติดในผู้ป่วยติดเชื้อเอชไอวี

ณัฏฐาพร ปียะสาธุกิจ, สุรจิต อาวสกุลฤทธิ์, จุฑาทิพย์ คินทรักษ์

ต่อมพาโรติคโตในผู้ป่วยที่ติดเชื้อเอชไอวีโดยส่วนมากเกิดจากโรคถุงน้ำ lymphoepithelial ซึ่งเป็นอาจพบเป็นอาการและอาการแสดงแรก ที่บ่งชี้ถึงการติดเชื้อเอชไอวี พบวาเกิดจากเซลล์เม็ดเลือดขาว lymphocyte แทรกในต่อมพาโรติดซึ่งเป็นการตอบสองของรางกายต่อเชื้อเอชไอวี โดยพยาธิกำเนิดยังไม่แน่ชัด การเจาะดูดด้วยเข็มเล็ก และส่งตรวจทางเซลล์วิทยา (FNA) เป็นการส่งตรวจเบื้องต้นที่สามารถให้การวินิจฉัยได้ โรคถุงน้ำ lymphoepithelial สามารถมีขนาดใหญ่และส่งผลให้ผิดรูปของใบหน้า โดยการรักษาเพื่อรักษาโรคและอาการของโรคนั้นมีหลายทางเลือกคือ การใช้ยา ต้าน retroviral การเจาะดูดระบายถุงน้ำด้วยเข็มเล็ก (FNA), การใช้รังสีรักษา, การฉีดสารเพื่อให้เกิดการอักเสบในถุงน้ำ (sclerosing therapy), และการผ่าตัดต่อมพาโรติด ในการศึกษานี้เป็นตัวอยางโรคถุงน้ำ lymphoepithelial ที่คิดเชื้อเอชไอวีและได้รับการรักษาโดยการผ่าตัด และติดตาม ผลการรักษาในระยะเวลา 1 เดือนหลังการผ่าตัด โดยผลการศึกษาในผู้ป่วยรายนี้ร่วมกับการทบทวนวรรณกรรมสรุปได้วาการรักษาโรคถุงน้ำ lymphoepithelial โดยการผ่าตัดต่อมพาโรติดให้ผลดีที่สุดการตอบสนองของโรคต่อการรักษาและความสวยงาม