## Outcomes of Endovascular Management of Aortic Arch Lesion

Attapoom Susupaus MD\*, Wittawat Pibul MD\*, Rakphun Swasdipanich MD\*, Saksan Jitvisate MD\*\*

\* Department of Cardiovascular and Thoracic Surgery, Rajavithi Hospital, College of Medicine, Rangsit University, Bangkok, Thailand \*\* Department of Radiology, Rajavithi Hospital, College of Medicine, Rangsit University, Bangkok, Thailand

**Objective:** Assess the outcomes of treating aortic diseases involving the transverse aortic arch with a hybrid approach in high-risk patients.

*Material and Method:* Between March 2008 and January 2010, 29 thoracic stent grafts were implanted in 15 patients with a ortic arch disease (mean age,  $66.9\pm9.34$  years) for a ortic arch repair of eight degenerative aneurysms, two complicated a ortic dissections, and five penetrating atheromatous ulcer or pseudoaneurysm. Debranching was performed to provide an adequate proximal a ortic landing zone, in five patients by a cervical approach and in four patients by a sternotomy approach. **Results:** The technical success rates for a ortic zone 0 patients (n = 4), zone 1 patients (n = 3), and zone 2 patients (n = 8) were 100%. The 30-day mortality rate was 6.7%. The actuarial survival was 80% over a mean follow-up of 11.7 months. The rate of stroke was 6.7%. There was type II endoleak in one patient.

*Conclusion:* The use of a hybrid endovascular and open surgical approach for the treatment of arch diseases is safe and effective at early follow-up, including the potential to offer therapy to patients who are not candidates for open repair.

Keywords: Thoracic aorta, Aortic arch, Aortic dissection, Endovascular repair, Stent graft

J Med Assoc Thai 2013; 96 (4): 416-22 Full text. e-Journal: http://jmat.mat.or.th

The diseases of aortic arch, especially those involving the mid to distal arch, are technically challenging to repair with conventional open techniques. These challenges relate to difficulties with exposure, need for deep hypothermic circulatory arrest, and frequent requirement for a two-stage approach to complete repair. Despite advances in surgical techniques, anesthesia, and intensive care management, reported mortality rates range between 7% and 12% and the rate of gross neurologic injury ranges from 4% to 12% with a direct correlation between advanced age and adverse outcome<sup>(1,2)</sup>. Aortic arch diseases or descending thoracic aortic with extension into the arch are often deemed unsuitable for endovascular repair owing to the close proximity of the supraaortic vessels. A combined endovascular and open approach has therefore been adopted as a valuable alternative<sup>(3)</sup>, consisting in supra-aortic debranching

Correspondence to:

and revascularization followed by stent-graft deployment.

This report presents the outcomes of clinical experience with endovascular treatment of aortic arch diseases after surgical transposition of supraaortic vessels.

#### **Material and Method**

The study protocol was approved by our institutional Clinical Research Committee and Ethics Committee on February 2, 2008. This series presents a review of a single-center experience of consecutive thoracic endovascular repair procedures involving the aortic arch between March 2008 and January 2010. Fifteen patients required stent-graft landing in the aortic arch: zone 0 to 2 (aortic arch map proposed by Ishimaru<sup>(3,4)</sup>). Among them, nine underwent a hybrid technique with supra-aortic debranching and simultaneous or staged endovascular stent grafting to treat complex aortic arch disease. There were 12 men and three women (mean age, 66.9±9.34 years; range, 53-84 years). All patients were unfit for open surgery because of serious comorbidities (ASA  $\geq$  III, n = 13, 86.7%). One patient had a history of an endovascular

Susupaus A, Department of Cardiovascular and Thoracic Surgery, Rajavithi Hospital, 2 Phayathai Road, Thungphayathai Rajthevee, Bangkok 10400, Thailand. Phone: 081-878-7186 E-mail: attapoom2000@yahoo.com

repair of aortoenteric fistula secondary to open repair of abdominal aortic aneurysm. The demographic characteristics of the study groups are outlined in Table 1. Furthermore, one (6.7%) operation was performed in an emergency setting. Indications for surgery included either fusiform (n = 8) or saccular (n = 5) aneurysms of the transverse arch (1 patient had aortobronchial fistula secondary to fusiform aneurysm). In two patients (13.3%), the aneurysm was secondary to aneurysmal formation of false lumen in aortic dissection. All 15 patients were considered to have an inadequate proximal landing zone for aortic arch stent-graft insertion, but only nine (60%) of them underwent surgical supra-aortic debranching and revascularization-via a cervical approach in five patients and through a median sternotomy in four patients. Patients were divided into three groups according to the proximal landing zone: 0, 1, or 2. Zone 0 was involved in four patients, zone 1 in three patients, and zone 2 in eight patients.

#### Pre-procedural imaging

All patients underwent spiral computed tomographic angiography (CTA) scanning with three-dimensional reconstruction before stent-graft placement to determine the location, length, and diameter of the aneurysm and the possible stent-graft landing zones, as well as to evaluate the suitability of the iliac and femoral arteries for vascular access. Stent-graft dimensions were calculated from the CTA images. The preoperative characteristics of the aortic lesions are summarized in Table 2.

#### Surgical procedure

All procedures took place in the surgical operating theatre, equipped with a portable digital angiographic system using a C-arm. All procedures were performed under general anesthesia. Spinal drain was routinely used in cases where the whole thoracic aorta was covered or in patients, who had their thoraco-abdominal/abdominal aorta previously repaired. Debranching procedures were performed before the deployment of the stent grafts in the same setting. Debranching and revascularization of supraaortic trunks with a prosthetic graft was performed in all zone 0 cases through a median sternotomy, after systemic heparinization and partial crossclamping of the ascending aorta, proximal end-to-side anastomosis was performed with a prosthetic 10-mm graft, followed by two end-to-end anastomosis to the brachiocephalic trunk and the left common carotid artery (LCCA) and

#### Table 1. Demographic data

	n	%
Age (mean, year)	66.9±9.34	
Gender (male/female)	12/3	80/20
Tobacco use	10	66.7
Preoperative comorbidities		
Diabetes mellitus	3	20.0
Coronary artery disease	7	46.7
Prior coronary revascularization	1	6.7
Chronic obstructive pulmonary disease	9	60.0
Congestive heart failure	2	13.3
Hypertension	12	80.0
Dyslipidemia	6	40.0
Renal insufficiency	2	13.3
Pathology		
Degenerative aneurysm	8	53.3
Aortobronchial fistula	1	6.7
Penetrating ulcer or pseudoaneurysm	5	33.3
Complicated chronic type B dissection	2	13.3
ASA score $\geq$ III	13	86.7
ASA III	9	60.0
ASA IV	3	20.0
ASA V	1	6.7
Emergency and urgency repair	3	20.0
Ruptured	1	6.7
Painful aneurysm	2	13.3

TEVAR = thoracic endovascular aortic repair;

ASA = American Society of Anesthesiologists

 Table 2.
 Preoperative characteristics of the aortic aneurysms

	Mean±SD (mm)	Range (mm)
Aneurysm length	99.73±28.04	60-136
Aneurysm diameter	63.93±5.80	53-72
Proximal neck diameter	32.80±3.49	26-38
Distal neck diameter	30.20±4.35	22-35

an end-to-end anastomosis to the LSA. In zone 1 patients, extra-anatomic revascularization of the LCCA and LSA was performed with a carotid-carotid bypass via retropharyngeal tunnel, followed by a left carotid-subclavian bypass (Fig. 1). Regarding revascularization of the left subclavian artery, in addition to debranching of the innominate and left carotid artery, was selectively performed, taking into account clinical, hemodynamic and imaging data. Specific indications for revascularising the left subclavian artery included previous coronary artery bypass grafting with patent left internal mammary artery, dominant left vertebral arterial circulation, right vertebral artery occlusion, diseased vertebro-basilar

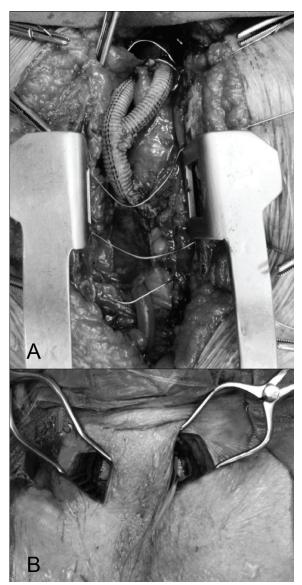

Fig. 1 Intraoperative photograph of a patient demonstrating. (A) Debranching of the supra-aortic vessels and (B) carotid-carotid-subclavian artery bypass.

system, anticipated extensive thoracic intercostal vessels coverage, previous thoraco-abdominal aortic surgery, the patient with left arm dialysis dependent or when the potential exists for retrograde perfusion of a type B dissection via a patent subclavian artery. The second part of the procedure consisted of stent-graft deployment to exclude aortic pathology. In zone 0 patients, stent-graft access was through ascending aortic conduit except one patient was accessed via transfemoral. The transfemoral approach for endovascular access was used in all zone 1 and 2

but one case, where stent-graft access was through retroperitoneal conduit due to severe stenosis of external iliac artery. Several commercially available stent-graft systems were employed. Balloon dilatation was selectively performed when a residual endoleak was noticed.

# *Intravascular device details, stent graft placement, and postoperative care*

All intravascular devices used were covered stent grafts, 16 Zenith TX2 devices (Cook Endovascular, Bloomington, IN), 12 Valiant devices (Medtronic, Inc., Minneapolis, MN), and one Excluder device (W. L. Gore & Associates, Elkton, MD). Stent graft dimensions were oversized by 10% to 20% compared with the landing zone diameters and were at least 25 to 35 mm longer than the aortic lesion to be treated. All the patients received an intravenous bolus of heparin at the dose of 75 UI/kg. Anticoagulation was maintained for 48 hours (preventive doses of low-weight heparin or calcic heparin according to the blood creatinin level) and then followed by aspirin (120 mg/d).

The mean number of stent graft used was two (range 1 to 4).

#### Follow-up

Follow-up consisted of standard chest roentgenography and injected spiral scanner or magnetic resonance before discharge and on the first or third, sixth, and twelfth months. Standard chest roentgenography and injected spiral scanner or magnetic resonance was performed every subsequent year. One patient was lost from follow-up. Mean follow-up was 11.7±8.18 months (range, 5.7 months-2.1 years).

#### **Definitions**

Outcome criteria and definitions, including technical success, significant inpatient morbidity and death, were based on recommended reporting standards for endovascular aortic aneurysm repair, published by the Society for Vascular Surgery Ad Hoc Committee on TEVAR Reporting Standards<sup>(5)</sup>. Primary technical success was defined on an intent-to-treat basis that begins with the implantation procedure and requires the successful introduction and deployment of the device in the absence of surgical conversion to open repair, death  $\leq$ 24 hours, type I or III endoleaks as evidenced by procedural angiography, or graft obstruction. Endoleak was defined by the persistence of blood flow outside the lumen of the endoluminal

graft but within the aneurysm sac as determined by an imaging study. Endoleaks were then classified according to the literature. Paraplegia or paraparesis observed immediately or upon awakening was defined as immediate neurologic deficits. Those occurring after a period of normal neurologic function were classified as delayed deficits. Any perioperative deaths, any primary or secondary endoleaks, any failures of the endovascular device, any reinterventions, and any deaths related to an aortic rupture or any sudden unexplained late deaths were considered as failures of the treatment.

#### Results

#### Perioperative outcome

The stent-graft was deployed successfully in all patients, with no surgical conversions. Primary technical success was achieved 100%. In eleven patients, the distal landing zone was at the mid-thoracic level (distal landing zone 4, thoracic segments T6-T8), whereas the rest of the patients had their entire thoracic aorta stented (distal landing zone 4, thoracic segments T11-T12). One death occurred within 30 days (6.7%) in the patient who had aneurysmal formation of aortic dissection with right aberrant subclavian artery. He underwent stent-graft deployment in zone 1 after extra-anatomic carotid-carotid bypass with left carotid-subclavian transposition and developed brainstem infarction.

Five patients (33.3%) had non-fatal morbid adverse events <30 days. The most common complications in order of frequency were pulmonary complications (26.7%), GI bleed (13.3%), recurrent laryngeal nerve injury (6.7%), sternal dehiscence (6.7%), and femoral emboli (6.7%).

Endoleak occurring either intra-operatively or within 30 days of intervention developed in one patient (6.7%).

#### Outcome on follow-up

The mean follow-up period for the whole study population was 11.7 months (range, 5.5-25.2 months). One patient was lost to follow-up. All endografts and supra-aortic bypass grafts remained patent during follow-up. No device failure, no migration, no kink or twist, and no secondary endoleak were observed beyond the thirtieth day after the procedure. No endovascular reinterventions were needed during the follow-up period. Late (up to the end of follow-up) mortality occurred in 13.3% of patients. None of the late deaths was associated with the aortic pathology or previous intervention. One patient died two months after the procedure from the 2009 influenza A (H1N1) infection, which was proved by positive throat swab culture. Another patient who underwent aortic valve replacement one year later died after the operation from ARDS secondary to aspirated pneumonia. During the follow-up, four complications were encountered in three patients. Morbidity was due to transient cerebrovascular episode and pulmonary complication in one patient, cardiac complication in one patient, and one patient with ischemia of the left upper limb, which was successfully treated by left carotid-subclavian bypass three months after the procedure. The patient with type II endoleak was managed conservatively. In all patients, follow-up CT scans showed mean progressive regression of aneurysm diameter size of 5.04±3.27 mm, 13.96±4.49 mm, and 16.83±4.88 mm after one month, six months, and one year respectively.

#### Discussion

Endovascular therapies are considered an evolutionary step toward less-invasive treatments for thoracic aortic diseases. Even though open surgical repair is considered the treatment of choice for aortic arch disease in low-risk patients, such invasive surgery is accompanied by significant in-hospital mortality rates, which, in a large study, exceed 20%<sup>(6)</sup>. Despite recent improvements in surgical outcomes, even in expert high-volume centers, it carries a perioperative mortality ranging from 7% to 17% and an adverse neurologic event rate ranging from 4% to  $12\%^{(1,2)}$ . Hybrid repair of the aortic arch with supra-aortic debranching prior to stent-graft deployment provides the advantage of reducing invasiveness by avoiding aortic crossclamping and circulatory arrest<sup>(7)</sup>. However, there are still many specific concerns about the durability of this approach as long-term follow-up data is still lacking. In addition, there are difficulties with the application of endovascular techniques in this area that are related to arch angulation, high blood flow, and substantial pulsatile movement of this portion of the aorta.

The reported incidence of endoleak ranges from 5% to 30%, particularly for type I<sup>(8,9)</sup>. However, our rate of type I and III endoleaks is 0%. We think that our good results are due to the preference in planning for the proximal landing zone. In zone 0 patient, we prefer to deploy the stent-graft in midportion of aorta, which allows stent-graft deployment in a straight vessel. Thus, stent-graft will have a longer landing zone and achieving a better seal than in a curved aortic arch. However, there is a difficulty with making proximal anastomosis of aortocarotid bypass. Our preference to perform end-to-end anastomosis in distal site may also help to avoid the possibility of a type 2 endoleak and prevents the possibility of cerebral embolization during stent-graft navigation through the aortic arch and deployment.

Most of the early reports on the use of stent grafts in the aortic arch suggested that the LSA need not be revascularized in most patients and that this might avoid the operative morbidity of a hybrid procedure<sup>(10-12)</sup>. More recent data, however, have been contradictory, with most studies supporting LSA revascularization<sup>(13-15)</sup>. In our institution, we chose to selectively revascularize the left subclavian artery in cases where previous coronary artery bypass grafting with patent left internal mammary artery, dominant left vertebral arterial circulation, right vertebral artery occlusion, diseased vertebro-basilar system, anticipated extensive thoracic intercostal vessels coverage, previous thoraco-abdominal aortic surgery, the patient with left arm dialysis dependent or when the potential exists for retrograde perfusion of a type B dissection via a patent subclavian artery. We identified one patient with ischemic symptom of left upper limb who had endograft coverage of the subclavian artery. However, this patient was successfully treated with carotid to subclavian bypass. We also had fatal stroke in right aberrant subclavian patient with aneurysmal dilatation of type B chronic dissection of aorta. Despite we had performed left carotid and subclavian arteries before the stent-graft was deployed as recommended by some authors<sup>(16,17)</sup>. As a result, we now routinely perform preoperative evaluation of the cerebral circulation and subclavian artery transposition or carotid to subclavian bypass in all patients with aortic arch disease. In the patient with aberrant right subclavian artery, we advocate routinely performing bilateral carotidsubclavian bypass. We suspect that this aggressive policy of arch branch reconstruction has contributed to an improvement in stroke rate over time and may contribute to optimal spinal cord perfusion.

Paraplegia is one of the most feared complications after repair of thoracic aneurysms. Although the endovascular repair of thoracic aortic aneurysms shows a promising reduction in operative morbidity compared with open surgery, the risk of spinal cord ischemia still exists. According to the literature, paraplegia occurs in 0% to 6% of cases<sup>(18,19)</sup>. Our experience is in line with the literature, reporting a perioperative mortality of 0%. Mechanisms of

spinal cord injury include the length of aortic coverage and peri/postoperative hypotension, as spinal cord perfusion pressure is directly related to systemic blood pressure and inversely proportional to cerebro-spinal fluid pressure<sup>(20)</sup>.Units must have robust policies in place for lumbar CSF drainage and postoperative blood pressure manipulation. The number of adverse events in this study was too small to assess an association between spinal drainage and the incidence of spinal cord injury.

#### Conclusion

The use of a hybrid endovascular and open surgical approach to the treatment of arch diseases appears safe and effective at early midterm follow-up and offers several advantages over conventional repair, including the potential to offer therapy to patients who are not candidates for open repair. To date, they have proven to be safe and highly effective when they are utilized in higher risk patients with a variety of aortic disorders. Careful selection of patients and consideration of anatomical features are required to achieve satisfactory results.

#### Limitations of the study

This study is limited by a small number of patients that affect the power of the study, and the few observation endpoints limited the statistical analysis. It is also series represents a single center limited experience with a retrospective analysis although data were prospectively collected. The relatively short follow-up does not allow making definite inference regarding the durability of this approach.

#### Acknowledgment

This study was supported by a grant from Rajavithi hospital.

#### **Potential conflicts of interest**

None.

#### References

- 1. Harrington DK, Walker AS, Kaukuntla H, Bracewell RM, Clutton-Brock TH, Faroqui M, et al. Selective antegrade cerebral perfusion attenuates brain metabolic deficit in aortic arch surgery: a prospective randomized trial. Circulation 2004; 110: II231-6.
- Strauch JT, Spielvogel D, Lauten A, Galla JD, Lansman SL, McMurtry K, et al. Technical advances in total aortic arch replacement. Ann

Thorac Surg 2004; 77: 581-9.

- Ishimaru S. Endografting of the aortic arch. J Endovasc Ther 2004; 11 (Suppl 2): II62-71.
- Mitchell RS, Ishimaru S, Ehrlich MP, Iwase T, Lauterjung L, Shimono T, et al. First International Summit on Thoracic Aortic Endografting: roundtable on thoracic aortic dissection as an indication for endografting. J Endovasc Ther 2002; 9 (Suppl 2): II98-105.
- Fillinger MF, Greenberg RK, McKinsey JF, Chaikof EL. Reporting standards for thoracic endovascular aortic repair (TEVAR). J Vasc Surg 2010; 52: 1022-33, 1033.e15.
- Okita Y, Ando M, Minatoya K, Kitamura S, Takamoto S, Nakajima N. Predictive factors for mortality and cerebral complications in arteriosclerotic aneurysm of the aortic arch. Ann Thorac Surg 1999; 67: 72-8.
- Criado FJ, Barnatan MF, Rizk Y, Clark NS, Wang CF. Technical strategies to expand stent-graft applicability in the aortic arch and proximal descending thoracic aorta. J Endovasc Ther 2002; 9 (Suppl 2): II32-8.
- Gottardi R, Funovics M, Eggers N, Hirner A, Dorfmeister M, Holfeld J, et al. Supra-aortic transposition for combined vascular and endovascular repair of aortic arch pathology. Ann Thorac Surg 2008; 86: 1524-9.
- 9. Hughes GC, Daneshmand MA, Balsara KR, Achneck HA, Sileshi B, Lee SM, et al. "Hybrid" repair of aneurysms of the transverse aortic arch: midterm results. Ann Thorac Surg 2009; 88: 1882-7.
- Rehders TC, Petzsch M, Ince H, Kische S, Korber T, Koschyk DH, et al. Intentional occlusion of the left subclavian artery during stent-graft implantation in the thoracic aorta: risk and relevance. J Endovasc Ther 2004; 11: 659-66.
- Peterson BG, Eskandari MK, Gleason TG, Morasch MD. Utility of left subclavian artery revascularization in association with endoluminal repair of acute and chronic thoracic aortic pathology. J Vasc Surg 2006; 43: 433-9.
- 12. Greenberg RK, O'Neill S, Walker E, Haddad F,

Lyden SP, Svensson LG, et al. Endovascular repair of thoracic aortic lesions with the Zenith TX1 and TX2 thoracic grafts: intermediate-term results. J Vasc Surg 2005; 41: 589-96.

- Orend KH, Zarbis N, Schelzig H, Halter G, Lang G, Sunder-Plassmann L. Endovascular treatment (EVT) of acute traumatic lesions of the descending thoracic aorta—7 years' experience. Eur J Vasc Endovasc Surg 2007; 34: 666-72.
- 14. Buth J, Harris PL, Hobo R, van Eps R, Cuypers P, Duijm L, et al. Neurologic complications associated with endovascular repair of thoracic aortic pathology: Incidence and risk factors. a study from the European Collaborators on Stent/Graft Techniques for Aortic Aneurysm Repair (EUROSTAR) registry. J Vasc Surg 2007; 46: 1103-10.
- 15. Rodriguez JA, Olsen DM, Shtutman A, Lucas LA, Wheatley G, Alpern J, et al. Application of endograft to treat thoracic aortic pathologies: a single center experience. J Vasc Surg 2007; 46: 413-20.
- Attmann T, Brandt M, Muller-Hulsbeck S, Cremer J. Two-stage surgical and endovascular treatment of an aneurysmal aberrant right subclavian (Lusoria) artery. Eur J Cardiothorac Surg 2005; 27: 1125-7.
- Lacroix V, Astarci P, Philippe D, Goffette P, Hammer F, Verhelst R, et al. Endovascular treatment of an aneurysmal aberrant right subclavian artery. J Endovasc Ther 2003; 10: 190-4.
- Kawaharada N, Morishita K, Kurimoto Y, Hyodoh H, Ito T, Harada R, et al. Spinal cord ischemia after elective endovascular stent-graft repair of the thoracic aorta. Eur J Cardiothorac Surg 2007; 31: 998-1003.
- Chiesa R, Melissano G, Marrocco-Trischitta MM, Civilini E, Setacci F. Spinal cord ischemia after elective stent-graft repair of the thoracic aorta. J Vasc Surg 2005; 42: 11-7.
- Amabile P, Grisoli D, Giorgi R, Bartoli JM, Piquet P. Incidence and determinants of spinal cord ischaemia in stent-graft repair of the thoracic aorta. Eur J Vasc Endovasc Surg 2008; 35: 455-61.

### ผลการรักษาโรคหลอดเลือดแดงใหญ่เอออร์ตาในบริเวณอาร์คด้วยหลอดเลือดเทียมแบบมีขดลวด

อรรถภูมิ สู่ศุภอรรถ, วิทวัส พิบูลย์, รักฝัน สวัสดิพาณิชย์, เสกสรร จิตวิเศษ

วัตถุประสงค์: เพื่อศึกษาผลของการรักษาและประเมินความเสี่ยงของการรักษาโรคหลอดเลือดแดงใหญ่เอออร์ตาในบริเวณอาร์ค ด้วยการผ่าตัดร่วมกับการใส่หลอดเลือดเทียมชนิดมีขดลวด ในผู้ป่วยที่มีความเสี่ยงสูง

วัสดุและวิธีการ: การศึกษาครั้งนี้ได้ทำระหว่างปี พ.ศ. 2551-2553 โดยการรักษาโรคหลอดเลือดแดงใหญ่เอออร์ตาในบริเวณอาร์ค ด้วยการผ่าตัดร่วมกับการใส่หลอดเลือดเทียมชนิดมีขดลวดรวมทั้งสิ้น 29 ชิ้น ในผู้ป่วยที่มีความเสี่ยงสูง 15 ราย อายุเฉลี่ย 66±9.34 ปี ซึ่งได้รับการวินิจฉัยเป็นโรคหลอดเลือดโป่งพอง 8 ราย โรคหลอดเลือดเซาะฉีกที่มีภาวะแทรกซ้อน 2 ราย และโรคหลอดเลือด โป่งพองเทียม (pseudoaneurysm) 5 ราย มีผู้ป่วยจำเป็นด้องได้รับการผ่าตัดต่าง ๆ ร่วมด้วย เพื่อขยายดำแหน่งที่เหมาะสมใน การวางหลอดเลือดเทียมทั้งสิ้น 9 ราย โดยทำผ่าน median sternotomy 4 ราย และผ่านบริเวณคอ (cervical approach) 5 ราย ผลการศึกษา: พบว่าผู้ป่วยทุกรายประสบความสำเร็จในการวางหลอดเลือดเทียมในตำแหน่งที่ต้องการ โดยวางในตำแหน่ง zone0 4 ราย zone1 3 ราย และ zone2 8 ราย อัตราการเสียชีวิตในช่วง 30 วันแรกหลังผ่าตัดเท่ากับ 6.7% และในช่วงเวลาติดตาม ศึกษาเฉลี่ย 11.7 เดือน พบว่าผู้ป่วยมีอัตราการรอดชีวิตหลังฝ่าตัดเฉลี่ย 80% อัตราการเกิดภาวะแทรกซ้อนทางสมองอย่างรุนแรง 6.7% และมีอัตราการเกิดการรั่วซึมของหลอดเลือดเทียม (endoleak) 1 ราย

ส**รุป:** จากการติดตามผลของการรักษาโรคหลอดเลือดแดงใหญ่เอออร์ตาในบริเวณอาร์ค ด้วยการผ่าตัดร่วมกับการใส่หลอดเลือดเทียม ชนิดมีขดลวด ในระยะสั้น พบว่าเป็นการรักษาที่ปลอดภัย และนับเป็นทางเลือกที่ดีของผู้ป่วยที่มีความเสี่ยงสูง ซึ่งไม่เหมาะกับการ ผ่าตัดเปิดช่องอกตามแบบปกติ