Case Report

Acute Flaccid Paralysis in Single Upper Limb with HFMD from Enterovirus71 Infection: Case Report and Review of the Literature

Sudarat Charoensanti MD¹

¹ Department of Pediatrics, Faculty of Medicine, Naresuan University, Phitsanulok, Thailand

Background: Human enterovirus71 [EV71] infection caused hand-foot-mouth disease [HFMD]. Although most of the symptoms are mild with fever and painful vesicular lesions on the hands, mouth, and oral mucosa, some patients developed serious neurological complications including acute brain stem encephalitis, aseptic meningitis, acute flaccid paralysis [AFP] mimicking paralytic poliomyelitis, Guillain-Barre syndrome, transverse myelitis, and cerebellar ataxia. The worldwide eradication of poliomyelitis, EV71 is the one of important causes of AFP.

Objective: To report a 1-year-old male patient who developed AFP in upper limb two days after the onset of HFMD.

Case Report: EV71 was isolated from a stool specimen after two days onset of AFP. The spinal magnetic resonance imaging [MRI] indicated that there was long strip high signal on T2WI and low signal on T1WI in cervical spinal cord at the level of C3 to C6 levels on sagittal images and low signal on T1WI and high signal on T2WI in unilateral anterior horn. He was treated with vitamin B1-6-12 and physical rehabilitation and still had residual motor weakness on proximal muscle at one-year follow-up.

Conclusion: EV71 infection was related to acute flaccid poliomyelitis-like. MRI showed the damage at anterior horn of the spinal cord with clinical correlation. Prognosis was poor because there was no established anti-viral treatments or ancillary treatments available for EV71, resulting in persistent motor weakness at long-term follow-up. Multi-limb paralysis and limbs weakness distribution with both upper and lower limbs weakness is the clinical predictive prognosis.

Keywords: Enterovirus71, Acute flaccid paralysis, Hand-foot-mouth disease, Neurological complication

J Med Assoc Thai 2018; 101 (3): 411-21 Website: http://www.jmatonline.com

Hand-foot-mouth disease [HFMD] is an epidemic disease occurring around the world. The typical skin lesions develop after two to three days of febrile illness characterized by multiple fluid-filled blisters appearing on the hands, feet, and inside the mouth. Enterovirus71 [EV71] is a common cause of HFMD⁽¹⁻ ⁸⁾ and associated with serious clinical manifestations characterized by acute brain stem encephalitis, aseptic meningitis, acute flaccid poliomyelitis-like paralysis, Guillain-Barre syndrome, transverse myelitis, and cerebellar ataxia⁽⁹⁻²¹⁾. Since the worldwide eradication of poliomyelitis, EV71 has been one of the important causes of acute flaccid paralysis [AFP](22). Sixty-five cases were detected and reported AFP associated with EV71 infection from eleven outbreaks between 1973 and 2012.

We are reporting a one-year-old male patient

Charoensanti S. Department of Pediatrics, Faculty of medicine, Naresuan University, Amphur Muang, Phitsanulok 65000, Thailand. Phone: + 66-55-965515, Fax: +66-55-965164 Email: Ploy4307160_@hotmail.com who developed AFP in single upper limb two days after the onset of HFMD. We did a literature review of the pathogenesis, clinical presentation, diagnostic assessment, outcome measure, and clinical predictive prognosis.

Case Report

A one-year-old, Thai male patient experienced acute onset of the right arm flaccid paralysis following 2-day period of prodromal with fever and HFMD. The motor power of right deltoid, biceps, and hand grip were graded 0 and absent deep tendon reflexes. His consciousness was preserved and the brainstem was also intact. At the onset of acute paralysis, he still had high grade fever and skin lesions.

He was referred and admitted at Naresuan University Hospital on day 5 of AFP. He was afebrile and had normal consciousness. The muscle strength of right wrist and hand grip were forth level on the Medical Research Council [MRC] scale and the right deltoid and the right bicep were second and third level,

Correspondence to:

How to cite this article: Charoensanti S. Acute flaccid paralysis in single upper limb with HFMD from enterovirus71 infection: case report and review of the literature. J Med Assoc Thai 2018;101:411-21.

respectively. Right bicep and triceps tendon reflexes were diminished. Other neurological examinations were normal. Due to gradually clinical improvement, her parents asked to delay the appointment for lumbar puncture and magnetic resonance imaging [MRI] as scheduled.

The cerebrospinal fluid [CSF] was obtained due to the persistent weakness as well as MRI, both were performed at 1 month after ictus. CSF glucose and CSF protein were 62 mg/dl and 23.5 mg/dl, respectively, with traumatic tab (RBC 1,000 cells/cumm, WBC 3 cells/cumm with neutrophil 1 cell and lymphocyte 2 cells). The spinal MRI (Figure 1) indicated long strip high signal on T2-weighted image [T2WI] and low signal on T1-weighted image [T1WI] in cervical spinal cord at the level of C3 to C6 levels, and on sagittal images with low signal on T1WI and high signal on T2WI in unilateral anterior horn. The contrastenhanced T1WIs did not show enhancement of the anterior horn cell lesions. EV71 was isolated from a stool specimen after two days onset of AFP. The stool was repeatedly cultured on day 4 after AFP and CFS polymerase chain reaction [PCR] for enterovirus was performed, which the results were both negative. He was treated with vitamin B1-6-12 and physical rehabilitation.

After one-year following-up, he was full recovered in distal muscle strength and muscle tone but still had residual motor weakness of proximal limb to strengthen II-III level.

Discussion

HFMD is an epidemic disease that occurs around the world. Several enterovirus under the family Piconarviridae cause HFMD including human EV71, coxackievirus, and ECHO virus⁽¹⁻⁸⁾. Age related to infection is identified as 4-years-old or younger children^(8,9,23-26) and the fatality rate is highest in infants at the age between 7 and 12 months old⁽¹⁸⁾. Epidemic EV71 infection is associated with variety of symptoms from mild fever, herpangina, HFMD to serious neurological complication such as acute brainstem encephalitis, aseptic meningitis, GBS, acute transverse myelitis, acute cerebellar ataxia, and AFP^(11-14,18,22,26-29). Most of the children with rhombencephalitis experience cardiopulmonary complication associated with high mortality rate^(2,4,8,11,19,26,33-37).

AFP is defined as the acute onset of flaccid limbs and absent tendon reflexes. EV71 related to AFP in HFMD is often seen in child less than three years old and has become one of the causes of AFP

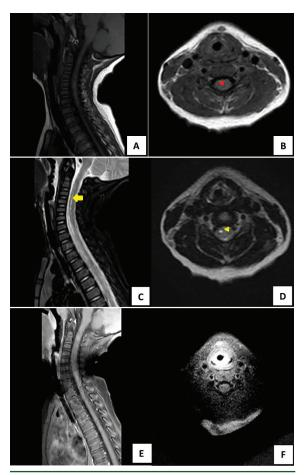

Figure 1. Persistent weakness of right upper limb 1 months after EV71 infection. A, B) Unenhanced saggittal and axial T1-weighted image shows hypointense lesions in the anterior horn cells of spinal cord at C5 level (arrowhead). C) Sagittal fast spin-echo T2-weighted (STIR) image shows a long-segment hyperintense lesion extending from C3 to C6 levels in the right anterior horn region (arrow). D) Axial fast spin-echo T2-weighted image at the same level as in B shows a hyperintense lesion in the right anterior horn region (arrowhead). E, F) Contrast-enhanced T1-weighted images do not show enhancement of the anterior horn cell lesions.

since the poliomyelitis has been eradicated through immunization^(22,38). The incidence rate of AFP with EV71 related to HFMD reported in 1973 in Japan outbreak was $2\%^{(39,40)}$, in 1975 in Bulgaria was 7.4%^(41,42), in 1977 in New York was $17\%^{(38)}$, in 1978 in Hungary was $4\%^{(43)}$, between 1988 and 1990 in Brazil was $58\%^{(28)}$, in 1998 in Taiwan was $10\%^{(12,27,29)}$, in 1999 in Western Australia was $1\%^{(30)}$, between 2003 and 2005 in Denver was $31\%^{(31)}$, and between 2008 and 2012 in China was $12.5\%^{(32)}$.

In 2011, an outbreak of HFMD affected 17,562

children in Thailand. Of these, six patients died and EV71 was recovered from two fatal rhombencephalitis cases⁽⁴⁵⁾. Recent study, in 2012 by Jiratchaya et al showed 704 cases of HFMD where EV71 was identified in 62 HFMD patients (8.8%)⁽¹⁾. Extremely high infection rate was observed in 1-year-old infant and higher incidence rate was found in the fall season, possibly attributable to contaminated water and environment⁽⁴⁵⁾. However, no patients having AFP with EV71 related HFMD had been reported in Thailand. In the present review, we reported a 1-year-old male patient who developed AFP in single upper limb two days after the onset of HFMD.

Previously, few studies reported on EV71 related with AFP (Table 1). Between 1973 and 2012, 65 cases of AFP associated with EV71 infection were detected and reported. About 90% of patients presented at less than two years of age. Cutaneous findings included multiple ulcers in the throat and soft palate, accompanied by rash or small vesicles on palms and soles (41 cases), oral ulcers (4 cases), erythema (1 case) and no skin lesion (6 cases). The symptoms of AFP can develop in 2- to 4-day period of prodromal illness with fever and skin lesion. Depending on the site of infection, acute onset of flaccid paralysis could be involved with one or more limbs in both upper and lower extremities. The unilateral weakness was often associated with upper limbs and the bilateral weakness usually involving lower limbs. Acute evolving flaccid quadriparesis was observed in six cases associated with acute brain stem encephalitis.

For diagnoses, mild CSF lymphocytic pleocytosis of 10 to 100 cells per µL is typical, but occasionally there may be none. The CSF protein and glucose concentration in CSF to plasma ratio is generally normal⁽³⁷⁾. Enterovirus is more common isolates from stool/rectum, throat and vesicle fluid. Viral shedding from gastrointestinal tract can be detected in the throat and stool up to 2 and 11 weeks after recover from HFMD or herpangina, respectively(42,46-48). EV71-RNA in stool is significantly more frequent in severe cases⁽³⁶⁾. Serum EV71-RNA is detected positive in 60% of severe cases and in 84.25% of uncomplicated cases, but in only 0% to 5% of CSF samples from patients with neurological diseases that are identified as virulent pathogen by culture or PCR^(12,36,43,48). The amplicon PCR assay is more sensitive than viral culture and is independent of the delay between the onset of symptoms and CSF collection, whereas the viral cultures are all negative in the sample collected more than 24 hours after the onset of symptoms in

patients with enteroviral meningitis⁽⁴⁹⁾. MRI is currently the preferred diagnostic modality for neurologic complications in children with EV71-infected HFMD characterize by hypo-intensity on T1WI and hyperintensity on T2WI predominantly involve anterior horn regions of spinal cord. In severe cases, the lesions may undergo cavity change^(41,50-52).

The pathological changes and pathogenesis in AFP of EV71 related HFMD were reviewed. The pathology showed EV71 infection had specific involvement in the same region as polio virus including dorsal nucleus of vagus nerve, medial longitudinal fasciculus, nucleus tractus solitary in dorsal medulla, abdocens nerve nucleus in dorsal pons, red nucleus, substantianigra, nucleus of trochlear nerve in the middle part of midbrain, putamen, thalamus, and anterior horn cell of spinal cord^(11,53,54). These affected mainly in the gray matter and inflammatory responses were demonstrated in autopsy⁽³⁷⁾. EV71 neuropathogenesis is still not fully understood⁽⁵⁵⁾. The EV71 virus is transmitted via the fecal-oral route of infection and causes persistent viremia and direct movement through the blood-brainbarrier. The rapid progression to neurological and cardiopulmonary complications within 3 to 5 days after the onset of EV71 infection and the positive staining of enteroviral antigens and nucleic acids in neurons of fatal cases suggested that viral replication and direct cytopathic effects of the virus on the host cells^(19,37,56). Degeneration and necrosis is one mechanism of neuronal damage. Another mechanism is explained by occlusive vasculitis from the inflammatory cells infiltration that leads to nucleus in grey matter ischemic change^(57,58). Recent studies suggested that EV71 infection increased the enhanced expression of IL-1, IL-6, IL-10, IL-13, IFN-y, and TNF and associated with life-threatening complications(4,10,59-61). To decrease the mortality rate in case of severe EV71 infection such as brain stem encephalitis, the expression of IFN- γ inducible protein 10 [IP-10] to enhance viral clearance, increase IFN-y expression and boost the infiltration of CD8 T cells are found in the plasma and CSF with kinetics similar to viral titers in the blood and brain⁽⁴⁾. Recent transgenic animal model studies demonstrated the specific viral receptor, Human Scavenger receptor B2 [SCARB2]⁽⁶²⁻⁶⁵⁾ and P-selectin glycoprotein ligand-1 [PSGL-1]⁽⁶⁹⁻⁷¹⁾, related to neurological diseases in vivo and may induce the local production of proinflammatory cytokines such as IP-10, MCP-1, IL-6, IL-8, and G-CSF levels, which had much higher levels in CSF than in plasma from patients with neurological damage⁽⁶⁹⁻⁷¹⁾.

	Age (month)	Skin lesion	Neurological complication/ AFP	MRI	CSF parameter: WBC (cells/mm ³) RBC (cells/mm ³) Protein (mg/dL) Glucose (mg/dL)	Positive EV71 specimens	Treatment/outcome	Reference
Japan 1973 (2 cases)	NA	HFMD	Both monoparesis lower extremities	NA	NA	NA	Both patients recovered in 40 days	39
Bulgaria 1975-1976 (8 cases)	NA	NA	NA	NA	NA	All feces	All recovered	41
New York 1977 (2 cases)	F/2	No skin rash	Aseptic meningitis, RLL paralysis	NA	WBC 165 L87% Protein 26 Glucose 100	Feces, throat viral culture	Fully recovered at 4 months followed-up	38
	F/16	No skin rash	Meningoencephalitis, urinary incontinence, RLL paralysis	NA	WBC 30 L50% Protein 16 Glucose 64	Serology/paired serum antibodies	Fully recovered in 1 week	
Hong Kong 1985 (5 cases)	81	Oral ulceration	RUL	NA	WBC 0	Serology/paired serum antibodies	Recovered	44
	9	HFMD	RUL	NA	WBC 500 L55%	Serology/paired serum antibodies	Recovered	
	17	HFMD	LUL	NA		Serology/paired serum antibodies	C5,6,7 signs persist	
	5	HFMD	LUL	NA	WBC 67 L32%	Serology/paired serum antibodies	C5,6,7 signs persist	
	4	Erythema	RUL	NA	WBC 25 L71%	Serology/paired serum antibodies	Recovered	
Australia 1987 (1 case)	NA	NA	NA	NA	NA	NA	NA	30
Brasil** 1988-1990 (5 case)	NA	NA	NA	NA	NA	Paired serum/ seroconversion	One with residual motor deficiency	28
Malasia 1997 (5 cases)	1 case report M/22	NA	LUL with brain stem encephalitis	NA	NA	NA	Death	4,58
Taiwan 1998 (7 cases)	F/16	HFMD	Fever, vomiting, lethargy, RLL weakness, tachycardia	Normal	WBC 33 Protein 22 Glucose 65	Feces	Recovered	13,29,34, 50,71
	F/18	HFMD	Fever, myoclonus, tremor, lethargy, tachypnea, tachycardia, LUL weakness	Enhancement of L anterior horn region of cord and ventral root, L2-4	WBC 83 Protein 43 Glucose 56	Feces	Recovered	
	M/6	HFMD,	Fever, myoclonus, tremor, lethargy, tachypnea, tachycardia, LUL weakness	T2 high signal intensity lesion in the L anterior horn region of the cervical cord, C3-6	WBC 80 Protein 49 Glucose 70	Feces	Recovered	
	M/30	Herpangina	Vomiting, fever, myoclonus, ataxia, bilateral lower limbs paralysis, transient neurogenic bladder	Contrast enhancement of bilateral ventral roots and T2 HS lesions in bilateral anterior horn, T8 to conus	WBC 41 Protein 85 Glucose64	Throat, feces	Improved, mild L leg weakness	
	F/16	HFMD,	RLL weakness	Long slit cavity lesion in the R anterior horn of cord from T10 to conus	WBC 44 Protein 43 Glucose 60	Feces	Improved, mild R leg weakness	
	M/5	HFMD	LUL weakness	T2 high signal intensity lesion in the L anterior horn region of cervical cord from C3-6	WBC 240 Protein 82 Glucose61	Throat	Recovered	
	M/1	HFMD	Bilateral lower limbs weakness	Bilateral anterior horn T2 high signal intensity lesions, lumbosacral cord	NA	Feces	Improved with sequelae	
Western Australia 1999 (1 case)	F/40	No rash	Meningitis, LUL (C5-6) monoplegia	NA	WBC 900 Protein 40	Feces, throat	Fully recovered within 2 weeks	27

Table 1. Previously reported prevalence of acute flaccid paralysis in infants and young children with enterovirus71 [EV71] infection

AFP = acute flaccid paralysis; MRI = magnetic resonance imaging; CSF = cerebrospinal fluid; WBC = white blood cell; RBC = red blood cell; NA = not available; M = male; F = female; HFMD = hand-foot-mouth disease; RLL = right lower limb; RUL = right upper limb; LLL = left lower limb; LUL = left upper limb; IVIG = intravenous immunoglobulin

Table 1. Continued

	Age (month)	Skin lesion	Neurological complication/ AFP	MRI	CSF parameter: WBC (cells/mm ³) RBC (cells/mm ³) Protein (mg/dL) Glucose (mg/dL)	Positive EV71 specimens	Treatment/outcome	Reference	
Denver 2003-2005 (5 cases)	M/6	Mouth ulcer	Meningoencephalitis, monoparesis	NA	WBC 228 RBC 43 Glucose 71 Protein 52	Rectal swab, throat,nasal,urine	Monoparesis	31	
	F/7	Mouth ulcer	Monoparesis	NA	Not determined because of CSF being grossly bloody	Throat and nasal swab	Monoparesis		
	M/60	No rash	Brainstem encephalitis quadriplegia	NA	WBC 76 RBC 8 Glucose 126 Protein 56	Rectal, nasal swab	Paralyzed, depend on mechanical ventilation		
	M/24	No rash	Meningoencephalitis, monoparesis	NA	WBC 55 RBC 95 Glucose 68 Protein 39	Throat, rectal swab	Recovered		
	F/24	No rash	Meninigitis, monoparesis	NA	WBC 11 RBC 0 Glucose 51 Protein 44	Throat	Monoparesis		
China August 2008-	NA	HFMD	LUL grade II	C2-5 left anterior horn cell	NA	NA	LUL grade IV	52	
November 2010 (9 case)	NA	HFMD	Encephalitis, LUL grade IV LLL grade III	C4-7, T8-L1 left anterior horn cell	NA	NA	LUL grade V LLL grade V		
	NA	HFMD	LUL & LLL grade III	C2-5 left anterior horn cell	NA	NA	LUL grade IV LLL grade V		
	NA	HFMD	Encephalitis, RUL grade III LUL grade II	C1-7 bilateral anterior horn cell	NA	NA	Both upper grade IV		
	NA	HFMD	Encephalitis, Both upper grade III RLL grade II LLL grade III	C3-4, T11-L1 bilateral anterior horn cell	NA	NA	Dead		
	NA	HFMD	Both upper grade I Both lower grade IV	T10-L1 right anterior horn cell	NA	NA	Both upper LLL grade V RLL grade IV		
	NA	HFMD	Both upper grade III RLL grade II LLL grade III	C2-5 bilateral anterior horn cell	NA	NA	RUL grade III RLL grade V		
	NA	HFMD	Encephalitis, Both upper grade 0 Both lower grade IV	C2-5 bilateral anterior horn cell	NA	NA	Both upper grade I Both lower grade V		
	NA	HFMD	RUL grade 0 LUL grade I Both lower grade III	C2-5 bilateral anterior horn cell	NA	NA	Loss follow-up		
China 2008-2012 (7 cases)	F/6	HFMD	Brainstem encephalitis, grade 0 all limbs paralysis	Contrast enhancement of the anterior horn roots in the whole spinal cord	NA	Feces	Dead	32	
	M/7	HFMD	Brainstem encephalitis, all limbs paralysis - grade I upper limbs - grade II lower limbs	Partial contrast enhancement of the anterior roots and anterior horns of the whole spinal cord	NA	Throat	Slightly high arch feet (2- year follow-up)		
	M/22	HFMD	Brain encephalitis, grade II both upper limbs	Bilateral abnormalities of anterior horn cells at C1-4	NA	Throat	Mild limb weakness		
	M/12	HFMD	Grade II in both lower limbs	Bilateral abnormalities of anterior horn cells at T10-L1	NA	CSF	Normal		

AFP = acute flaccid paralysis; MRI = magnetic resonance imaging; CSF = cerebrospinal fluid; WBC = white blood cell; RBC = red blood cell; NA = not available; M = male; F = female; HFMD = hand-foot-mouth disease; RLL = right lower limb; RUL = right upper limb; LLL = left lower limb; LUL = left upper limb; IVIG = intravenous immunoglobulin

Table 1. Continued

	Age (month)	Skin lesion	Neurological complication/ AFP	MRI	CSF parameter: WBC (cells/mm ³) RBC (cells/mm ³) Protein (mg/dL) Glucose (mg/dL)	Positive EV71 specimens	Treatment/outcome	Reference	
	M/12	HFMD	Grade I-II in both lower limbs	Bilateral abnormalities of anterior horn cells at T9-L, bilateral contrast enhancement of the anterior roots	NA	Feces	Normal		
	M/24	HFMD	Grade 0 in RUL	Bilateral abnormalities of anterior horn cells at C4-7	NA	Throat	Mild upper limb weakness		
	F/24	HFMD	Grade I in LLL	Left-sided abnormalities of anterior horn cells at T9-L1	NA	CSF	Normal		
China May-August 2011	F/60	HFMD	Both lower limbs grade II	ventral horn T10-L1	WBC 18	NA	IVIG/recovery	51	
(16 cases)	M/13	HFMD	LLL grade IV RLL grade II	Right side T10-12	WBC 16	NA	IVIG/recovery		
	M/48	HFMD	LLL grade 0 RLL grade III	Left side T10-L1	WBC 2	NA	Weakness grade III		
	M/16	HFMD	Both upper & lower grade IV	C2-5	WBC 10	NA	IVIG/mild weakness		
	M/18	HFMD	Brainstem encephalitis Both upper grade IV Both lowet grade III	Ventral horn C1-3	WBC 3	NA	IVIG/recovery		
	F/8	HFMD	Brainstem encephalitis, Both upper grade IV LLL grade III	Left lateral and ventral horn T10-11	WBC 12	NA	IVIG/weakness grade III+		
	M/12	HFMD	LLL grade 0 RLL grade IV	Left side T10-11	WBC 10	NA	Weakness grade III+		
	M/18	HFMD	Both lower grade III	Anterior horn cells C1-5	WBC 30	NA	IVIG/recovery		
	F/16	HFMD	LUL grade 0 RUL & LLL & RLL grade IV	Left side&venrtral hornl C5-7	WBC 15	NA	Weakness grade II		
	M/17	HFMD	Brainstem encephalitis LUL grade III RUL & LLL & RLL grade I	Anterior horn cells at C1-7	WBC 12	NA	IVIG/mild weakness		
	F/20	HFMD	LLL grade III	Left side T11-12	WBC 30	NA	Recovery		
	M/6	HFMD	LLL grade 0 RLL grade III	Left side T10-L1	WBC 15	NA	IVIG/weakness grade III		
	F/16	HFMD	LUL grade 0 RUL grade III RLL grade III	Not done	WBC 110	NA	IVIG/weakness grade II		
	F/18	HFMD	LLL grade 0 RLL grade III	Left side T11-L1	WBC 10	NA	IVIG/weakness grade III		
	M/9	HFMD	Brainstem encephalitis RUL grade 0	Right side C2-7	WBC 6	NA	IVIG/weakness grade II		
	M36	HFMD	LLL grade IV RLL grade II	Right side T11-12	WBC 17	NA	IVIG/mild weakness		
This study	M/12	HFMD	Grade 0 in RUL	Right -sided abnormalities of anterior horn cells at C3-6	WBC 3 (N1,L2) RBC 1,000 (traumatic tab) Protein 23.5 Glucose 62	Feces	Residual proximal right upper limb weakness		

AFP = acute flaccid paralysis; MRI = magnetic resonance imaging; CSF = cerebrospinal fluid; WBC = white blood cell; RBC = red blood cell; NA = not available; M = male; F = female; HFMD = hand-foot-mouth disease; RLL = right lower limb; RUL = right upper limb; LLL = left lower limb; LUL = left upper limb; IVIG = intravenous immunoglobulin

In contrast to poliovirus-related AFP, EV71-related AFP has better prognosis in long-term follow-up⁽⁷¹⁾. Treatment with Intravenous immunoglobulin [IVIG] did not significantly improve the clinical outcome⁽⁵¹⁾. There were no significant associations between CSF

virus isolation and mortality as well as clinical features associated with poor prognosis. Most of the patients had complete recovery or persistent mild weakness, except three fatal cases of AFP associated with acute brainstem encephalitis^(3,52,54,58). In this review, the clinical predictive prognosis was analyzed by t-test and Chi-square test with SPSS 17.0 (Table 2). Sex, age less than one year, brain involvement, and skin lesion were not significantly different in the children that fully recovered when compared to the children with neurologic sequel whereas multi-limb paralysis and limbs weakness distribution with both upper and lower limbs weakness were the worse prognosis clinical outcome. Chen et al mentioned the patients' recovery order begun with distal limbs and slowly recovered in proximal muscle strengthen and muscle tone⁽³²⁾. The follow-up findings in previous studies showed reversible depended on the size of the lesion and severity of the disease, and bilateral anterior horn lesions may have a less favorable outcome.

Conclusion

Since routine poliovirus immunization systems was initiated and poliomyelitis was eradicated, EV71 has been viewed as the main cause of AFP related HFMD. Even though many clinical trials for antiviral strategies against EV71 and EVs immunization have been developed, but they are still not available. These

 Table 2.
 Clinical predictive prognosis of acute flaccid paralysis in infants and young children with enterovirus71 infection

Clinical predictive prognosis	Ou	<i>p</i> -value	
	Fully recovery n (%)	Neurological sequale n (%)	
Sex (n = 40)			0.361
Male Female	9 (22.5) 8 (20.0)	()	
Age (n = 45)			0.787
≤1 year >1 year	8 (17.8) 12 (26.7)	()	
Number of limbs weakness (n = 5	5)		0.024*
Monoplegia Multi-limb paralysis	15 (27.3) 8 (14.5)	11 (20.0) 21 (38.2)	
Upper vs. lower limb involvement	t (n = 51)		0.081
Upper limbs Lower limbs Both upper and lower limbs	7 (13.7) 12 (23.5) 3 (5.9)	8 (15.7) 9 (17.6) 12 (23.5)	
Limbs weakness distribution (n =	51)		0.031*
Only upper or lower limbs weakness	19 (37.3)	17 (33.3)	
Both upper and lower limbs	3 (5.9)	12 (23.5)	
Brain involvement (n = 55)			0.832
Brain involvement No brain involvement	10 (18.2) 13 (23.6)	13 (23.6) 19 (34.5)	
Skin lesion (n = 55)			0.361
Skin lesion No skin lesion	18 (32.7) 5 (9.1)	28 (50.9) 4 (7.3)	
* <i>p</i> <0.05			

might lead to sequel of limb dysfunction and worse prognosis. The EV71-associated HFMD is an epidemic disease transmitted via the fecal-oral route and attributable to contaminated water and environment. Therefore, good sanitation and clean environment, especially drinking boiled water and regular hand washing, should be strongly emphasized for prevention of EV71 infection in epidemic area.

What is already known on this topic?

HFMD is an epidemic disease and associates with serious clinical manifestations characterized by acute brain stem encephalitis, aseptic meningitis, acute flaccid poliomyelitis-like paralysis, Guillain-Barre syndrome, transverse myelitis, and cerebellar ataxia.

What this study adds?

No case of EV71-related AFP has been reported in Thailand. In this study, EV71-related AFP might be leading to sequel of limb dysfunction and worse prognosis. According to the articles reviewed, multilimb paralysis and limbs weakness distribution with both upper and lower limbs weakness are significant clinical predictive prognosis. As EV- immunization is still not available, personal hygiene is very important and should be strongly emphasized for protection against EV71 infection in epidemic area.

Acknowledgment

The author would like to thank Dr. Nongluk Oilmungmoon, pediatric radiologist for providing the images shown in Figure 1, Showket Hasan, PhD student, Faculty of Medical Science, Naresuan University, Thailand for the grammatical reviewing with the manuscript, and Mr. Charoen Tangpattanasombat for Chinese documents translation.

Potential conflicts of interest

The authors declare no conflict of interest.

References

- Puenpa J, Mauleekoonphairoj J, Linsuwanon P, Suwannakarn K, Chieochansin T, Korkong S, et al. Prevalence and characterization of enterovirus infections among pediatric patients with hand foot mouth disease, herpangina and influenza like illness in Thailand, 2012. PLoS One 2014;9:e98888.
- Ni H, Yi B, Yin J, Fang T, He T, Du Y, et al. Epidemiological and etiological characteristics of hand, foot, and mouth disease in Ningbo, China, 2008-2011. J Clin Virol 2012;54:342-8.

- Chua KB, Kasri AR. Hand foot and mouth disease due to enterovirus 71 in Malaysia. Virol Sin 2011; 26:221-8.
- Shen FH, Tsai CC, Wang LC, Chang KC, Tung YY, Su IJ, et al. Enterovirus 71 infection increases expression of interferon-gamma-inducible protein 10 which protects mice by reducing viral burden in multiple tissues. J Gen Virol 2013;94:1019-27.
- He SJ, Han JF, Ding XX, Wang YD, Qin CF. Characterization of enterovirus 71 and coxsackievirus A16 isolated in hand, foot, and mouth disease patients in Guangdong, 2010. Int J Infect Dis 2013;17:e1025-30.
- Wu Y, Yeo A, Phoon MC, Tan EL, Poh CL, Quak SH, et al. The largest outbreak of hand; foot and mouth disease in Singapore in 2008: the role of enterovirus 71 and coxsackievirus A strains. Int J Infect Dis 2010;14:e1076-81.
- Park SH, Choi SS, Oh SA, Kim CK, Cho SJ, Lee JH, et al. Detection and characterization of enterovirus associated with herpangina and hand, foot, and mouth disease in Seoul, Korea. Clin Lab 2011;57:959-67.
- Zou XN, Zhang XZ, Wang B, Qiu YT. Etiologic and epidemiologic analysis of hand, foot, and mouth disease in Guangzhou city: a review of 4,753 cases. Braz J Infect Dis 2012;16:457-65.
- 9. Chen SC, Chang HL, Yan TR, Cheng YT, Chen KT. An eight-year study of epidemiologic features of enterovirus 71 infection in Taiwan. Am J Trop Med Hyg 2007;77:188-91.
- 10. Zhu D, Zhao XY, Yao Y, Dai FF, He H, Li RQ, et al. A new factor influencing pathogen detection by molecular assay in children with both mild and severe hand, foot, and mouth disease. Diagn Microbiol Infect Dis 2013;76:162-7.
- Chen F, Li J, Liu T, Wang L, Li Y. MRI characteristics of brainstem encephalitis in handfoot-mouth disease induced by enterovirus type 71--will different MRI manifestations be helpful for prognosis? Eur J Paediatr Neurol 2013;17: 486-91.
- 12. Abzug MJ. The enteroviruses: problems in need of treatments. J Infect 2014;68 (Suppl 1):S108-14.
- Huang CC, Liu CC, Chang YC, Chen CY, Wang ST, Yeh TF. Neurologic complications in children with enterovirus 71 infection. N Engl J Med 1999; 341:936-42.
- 14. Yip CC, Lau SK, Woo PC, Yuen KY. Human enterovirus 71 epidemics: what's next? Emerg Health Threats J 2013;6:19780.

- Ooi MH, Wong SC, Lewthwaite P, Cardosa MJ, Solomon T. Clinical features, diagnosis, and management of enterovirus 71. Lancet Neurol 2010;9:1097-105.
- 16. Chen SP, Huang YC, Li WC, Chiu CH, Huang CG, Tsao KC, et al. Comparison of clinical features between coxsackievirus A2 and enterovirus 71 during the enterovirus outbreak in Taiwan, 2008: a children's hospital experience. J Microbiol Immunol Infect 2010;43:99-104.
- Lu CY, Lee CY, Kao CL, Shao WY, Lee PI, Twu SJ, et al. Incidence and case-fatality rates resulting from the 1998 enterovirus 71 outbreak in Taiwan. J Med Virol 2002;67:217-23.
- Gao LD, Hu SX, Zhang H, Luo KW, Liu YZ, Xu QH, et al. Correlation analysis of EV71 detection and case severity in hand, foot, and mouth disease in the Hunan Province of China. PLoS One 2014; 9:e100003.
- Yang TT, Huang LM, Lu CY, Kao CL, Lee WT, Lee PI, et al. Clinical features and factors of unfavorable outcomes for non-polio enterovirus infection of the central nervous system in northern Taiwan, 1994-2003. J Microbiol Immunol Infect 2005;38:417-24.
- 20. Xu W, Liu CF, Yan L, Li JJ, Wang LJ, Qi Y, et al. Distribution of enteroviruses in hospitalized children with hand, foot and mouth disease and relationship between pathogens and nervous system complications. Virol J 2012;9:8.
- Solomon T, Lewthwaite P, Perera D, Cardosa MJ, McMinn P, Ooi MH. Virology, epidemiology, pathogenesis, and control of enterovirus 71. Lancet Infect Dis 2010;10:778-90.
- 22. Melnick JL. Enterovirus type 71 infections: a varied clinical pattern sometimes mimicking paralytic poliomyelitis. Rev Infect Dis 1984;6 Suppl 2:S387-S390.
- 23. Li W, Yi L, Su J, Lu J, Zeng H, Guan D, et al. Seroepidemiology of human enterovirus71 and coxsackievirusA16 among children in Guangdong province, China. BMC Infect Dis 2013;13:322.
- 24. Mao LX, Wu B, Bao WX, Han FA, Xu L, Ge QJ, et al. Epidemiology of hand, foot, and mouth disease and genotype characterization of Enterovirus 71 in Jiangsu, China. J Clin Virol 2010;49:100-4.
- Lee MS, Chiang PS, Luo ST, Huang ML, Liou GY, Tsao KC, et al. Incidence rates of enterovirus 71 infections in young children during a nationwide epidemic in Taiwan, 2008-09. PLoS Negl Trop Dis 2012;6:e1476.

- 26. Liu MY, Liu W, Luo J, Liu Y, Zhu Y, Berman H, et al. Characterization of an outbreak of hand, foot, and mouth disease in Nanchang, China in 2010. PLoS One 2011;6:e25287.
- 27. McMinn P, Stratov I, Nagarajan L, Davis S. Neurological manifestations of enterovirus 71 infection in children during an outbreak of hand, foot, and mouth disease in Western Australia. Clin Infect Dis 2001;32:236-42.
- Takimoto S, Waldman EA, Moreira RC, Kok F, Pinheiro FP, Saes SG, et al. Enterovirus 71 infection and acute neurological disease among children in Brazil (1988-1990). Trans R Soc Trop Med Hyg 1998;92:25-8.
- 29. Ho M, Chen ER, Hsu KH, Twu SJ, Chen KT, Tsai SF, et al. An epidemic of enterovirus 71 infection in Taiwan. Taiwan Enterovirus Epidemic Working Group. N Engl J Med 1999;341:929-35.
- Gilbert GL, Dickson KE, Waters MJ, Kennett ML, Land SA, Sneddon M. Outbreak of enterovirus 71 infection in Victoria, Australia, with a high incidence of neurologic involvement. Pediatr Infect Dis J 1988;7:484-8.
- 31. Pérez-Vélez CM, Anderson MS, Robinson CC, McFarland EJ, Nix WA, Pallansch MA, et al. Outbreak of neurologic enterovirus type 71 disease: a diagnostic challenge. Clin Infect Dis 2007;45:950-7.
- 32. Chen F, Liu T, Li J, Xing Z, Huang S, Wen G. MRI characteristics and follow-up findings in patients with neurological complications of enterovirus 71-related hand, foot, and mouth disease. Int J Clin Exp Med 2014;7:2696-704.
- Chen KT, Chang HL, Wang ST, Cheng YT, Yang JY. Epidemiologic features of hand-foot-mouth disease and herpangina caused by enterovirus 71 in Taiwan, 1998-2005. Pediatrics 2007;120: e244-e252.
- 34. Wang SM, Liu CC, Tseng HW, Wang JR, Huang CC, Chen YJ, et al. Clinical spectrum of enterovirus 71 infection in children in southern Taiwan, with an emphasis on neurological complications. Clin Infect Dis 1999;29:184-90.
- 35. Lin TY, Twu SJ, Ho MS, Chang LY, Lee CY. Enterovirus 71 outbreaks, Taiwan: occurrence and recognition. Emerg Infect Dis 2003;9:291-3.
- 36. Wang Y, Zou G, Xia A, Wang X, Cai J, Gao Q, et al. Enterovirus 71 infection in children with hand, foot, and mouth disease in Shanghai, China: epidemiology, clinical feature and diagnosis. Virol J 2015;12:83.

- 37. Chan LG, Parashar UD, Lye MS, Ong FG, Zaki SR, Alexander JP, et al. Deaths of children during an outbreak of hand, foot, and mouth disease in sarawak, malaysia: clinical and pathological characteristics of the disease. For the Outbreak Study Group. Clin Infect Dis 2000;31:678-83.
- 38. Chonmaitree T, Menegus MA, Schervish-Swierkosz EM, Schwalenstocker E. Enterovirus 71 infection: report of an outbreak with two cases of paralysis and a review of the literature. Pediatrics 1981;67:489-93.
- Ishimaru Y, Nakano S, Yamaoka K, Takami S. Outbreaks of hand, foot, and mouth disease by enterovirus 71. High incidence of complication disorders of central nervous system. Arch Dis Child 1980;55:583-8.
- Tagaya I, Tachibana K. Epidemic of hand, foot and mouth disease in Japan, 1972-1973: difference in epidemiologic and virologic features from the previous one. Jpn J Med Sci Biol 1975;28:231-4.
- Chumakov M, Voroshilova M, Shindarov L, Lavrova I, Gracheva L, Koroleva G, et al. Enterovirus 71 isolated from cases of epidemic poliomyelitis-like disease in Bulgaria. Arch Virol 1979;60:329-40.
- 42. Koroleva GA, Gracheva LA, Voroshilova MK. Isolation of type 71 enterovirus from patients with a poliomyelitis-like disease during an outbreak in Bulgaria. Vopr Virusol 1978;611-8.
- 43. Nagy G, Takatsy S, Kukan E, Mihaly I, Domok I. Virological diagnosis of enterovirus type 71 infections: experiences gained during an epidemic of acute CNS diseases in Hungary in 1978. Arch Virol 1982;71:217-27.
- Samuda GM, Chang WK, Yeung CY, Tang PS. Monoplegia caused by Enterovirus 71: an outbreak in Hong Kong. Pediatr Infect Dis J 1987;6:206-8.
- 45. Tantiworrawit P, Buathong R, SingkhamP, Pansripong W, Wangteeraprasert T, Pratoomsri N. Fatal Enterovirus71 encephalitis among Children in Lopburi Province, Thailand, August-September 2011. W Epemiol Surveil Rep Thai 2013;44: 289-99.
- Kieslich M, Acconci D, Berger A, Jarisch A, Bohles H, Bollinger M, et al. Diagnosis and outcome of neurotropic enterovirus infections in childhood. Klin Padiatr 2002;214:327-31.
- 47. Fan X, Jiang J, Liu Y, Huang X, Wang P, Liu L, et al. Detection of human enterovirus 71 and Coxsackievirus A16 in an outbreak of hand, foot, and mouth disease in Henan Province, China in

2009. Virus Genes 2013;46:1-9.

- 48. Ooi MH, Solomon T, Podin Y, Mohan A, Akin W, Yusuf MA, et al. Evaluation of different clinical sample types in diagnosis of human enterovirus 71-associated hand-foot-and-mouth disease. J Clin Microbiol 2007;45:1858-66.
- Yerly S, Gervaix A, Simonet V, Caflisch M, Perrin L, Wunderli W. Rapid and sensitive detection of enteroviruses in specimens from patients with aseptic meningitis. J Clin Microbiol 1996;34: 199-201.
- Shen WC, Tsai C, Chiu H, Chow K. MRI of Enterovirus 71 myelitis with monoplegia. Neuroradiology 2000;42:124-7.
- 51. Peng BW, Du ZH, Li XJ, Lin HS, Liu HS, Chen WX, et al. Evolution and prognosis of the acute flaccid paralysis associated with enterovirus 71 infection evaluated through a clinical and magnetic resonance imaging follow-up study. Zhonghua Er Ke Za Zhi 2012;50:255-60.
- 52. Liu K, Ma YX, Zhang CB, Chen YP, Ye XJ, Bai GH, et al. Neurologic complications in children with enterovirus 71-infected hand-footmouth disease: clinical features, MRI findings and follow-up study. Zhonghua Yi Xue Za Zhi 2012;92:1742-6.
- 53. Wong KT, Munisamy B, Ong KC, Kojima H, Noriyo N, Chua KB, et al. The distribution of inflammation and virus in human enterovirus 71 encephalomyelitis suggests possible viral spread by neural pathways. J Neuropathol Exp Neurol 2008;67:162-9.
- 54. Ong KC, Badmanathan M, Devi S, Leong KL, Cardosa MJ, Wong KT. Pathologic characterization of a murine model of human enterovirus 71 encephalomyelitis. J Neuropathol Exp Neurol 2008;67:532-42.
- 55. Weng KF, Chen LL, Huang PN, Shih SR. Neural pathogenesis of enterovirus 71 infection. Microbes Infect 2010;12:505-10.
- 56. Shieh WJ, Jung SM, Hsueh C, Kuo TT, Mounts A, Parashar U, et al. Pathologic studies of fatal cases in outbreak of hand, foot, and mouth disease, Taiwan. Emerg Infect Dis 2001;7:146-8.
- 57. Chan KP, Goh KT, Chong CY, Teo ES, Lau G, Ling AE. Epidemic hand, foot and mouth disease caused by human enterovirus 71, Singapore. Emerg Infect Dis 2003;9:78-85.
- 58. Shekhar K, Lye MS, Norlijah O, Ong F, Looi LM, Khuzaiah R, et al. Deaths in children during an outbreak of hand, foot and mouth disease in

Peninsular Malaysia--clinical and pathological characteristics. Med J Malaysia 2005;60:297-304.

- Lin TY, Hsia SH, Huang YC, Wu CT, Chang LY. Proinflammatory cytokine reactions in enterovirus 71 infections of the central nervous system. Clin Infect Dis 2003;36:269-74.
- 60. Ye N, Gong X, Pang LL, Gao WJ, Zhang YT, Li XL, et al. Cytokine responses and correlations thereof with clinical profiles in children with enterovirus 71 infections. BMC Infect Dis 2015; 15: 225.
- Li H, Li S, Zheng J, Cai C, Ye B, Yang J, et al. Cerebrospinal fluid Th1/Th2 cytokine profiles in children with enterovirus 71-associated meningoencephalitis. Microbiol Immunol 2015;59:152-9.
- 62. Fujii K, Nagata N, Sato Y, Ong KC, Wong KT, Yamayoshi S, et al. Transgenic mouse model for the study of enterovirus 71 neuropathogenesis. Proc Natl Acad Sci U S A 2013;110:14753-8.
- 63. Bek EJ, McMinn PC. The pathogenesis and prevention of encephalitis due to human enterovirus 71. Curr Infect Dis Rep 2012;14:397-407.
- Yamayoshi S, Fujii K, Koike S. Receptors for enterovirus 71. Emerg Microbes Infect 2014;3: e53.
- 65. Yamayoshi S, Fujii K, Koike S. Scavenger receptor b2 as a receptor for hand, foot, and mouth disease and severe neurological diseases. Front Microbiol 2012;3:32.
- 66. Kataoka C, Suzuki T, Kotani O, Iwata-Yoshikawa N, Nagata N, Ami Y, et al. The role of VP1 amino acid residue 145 of enterovirus 71 in viral fitness and pathogenesis in a cynomolgus monkey model. PLoS Pathog 2015;11:e1005033.
- Nishimura Y, Shimojima M, Tano Y, Miyamura T, Wakita T, Shimizu H. Human P-selectin glycoprotein ligand-1 is a functional receptor for enterovirus 71. Nat Med 2009;15:794-7.
- 68. Nishimura Y, Wakita T, Shimizu H. Tyrosine sulfation of the amino terminus of PSGL-1 is critical for enterovirus 71 infection. PLoS Pathog 2010;6:e1001174.
- 69. Hsiao HB, Chou AH, Lin SI, Lien SP, Liu CC, Chong P, et al. Delivery of human EV71 receptors by adeno-associated virus increases EV71 infection-induced local inflammation in adult mice. Biomed Res Int 2014;2014:878139.
- 70. Zhang Y, Liu H, Wang L, Yang F, Hu Y, Ren X, et al. Comparative study of the cytokine/chemokine response in children with differing disease severity in enterovirus 71-induced hand, foot, and mouth

disease. PLoS One 2013;8:e67430.

- 71. Chen CY, Chang YC, Huang CC, Lui CC, Lee KW, Huang SC. Acute flaccid paralysis in infants and young children with enterovirus 71 infection: MR imaging findings and clinical correlates. AJNR Am J Neuroradiol 2001;22:200-5.
- 72. Zhang D, Lu J, Lu J. Enterovirus 71 vaccine: close but still far. Int J Infect Dis 2010;14:e739-43.
- Kok CC. Therapeutic and prevention strategies against human enterovirus 71 infection. World J Virol 2015;4:78-95.
- 74. Chang LY, King CC, Hsu KH, Ning HC, Tsao

KC, Li CC, et al. Risk factors of enterovirus 71 infection and associated hand, foot, and mouth disease/herpangina in children during an epidemic in Taiwan. Pediatrics 2002;109:e88.

- 75. Ruan F, Yang T, Ma H, Jin Y, Song S, Fontaine RE, et al. Risk factors for hand, foot, and mouth disease and herpangina and the preventive effect of hand-washing. Pediatrics 2011;127:e898-e904.
- 76. Zhang X, Wang H, Ding S, Wang X, Chen X, Wo Y, et al. Prevalence of enteroviruses in children with and without hand, foot, and mouth disease in China. BMC Infect Dis 2013;13:606.